Case #1



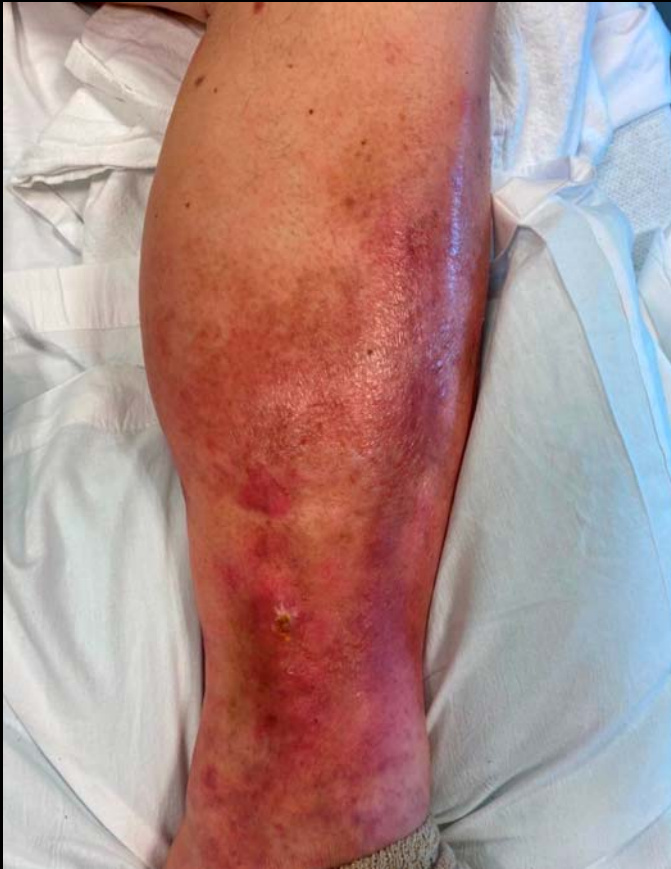

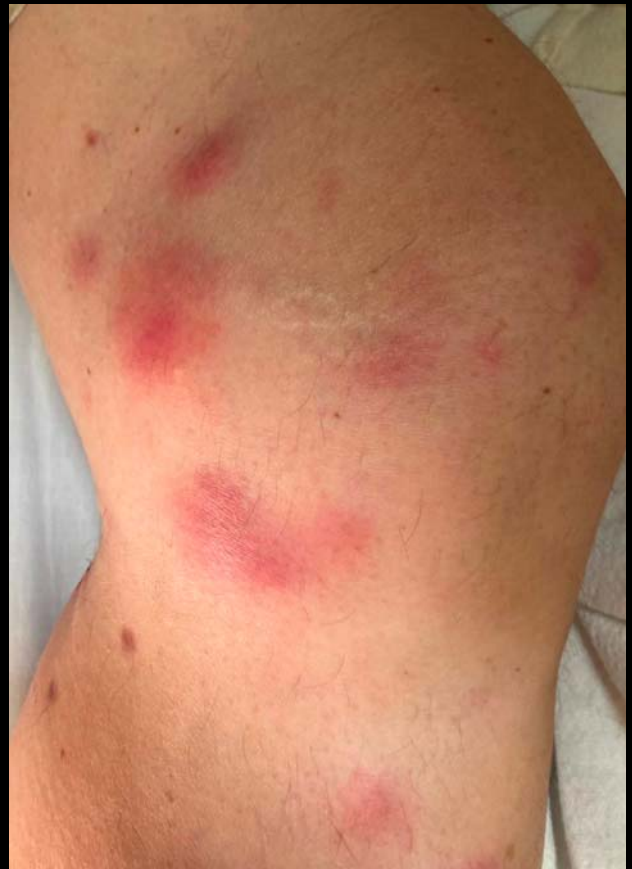

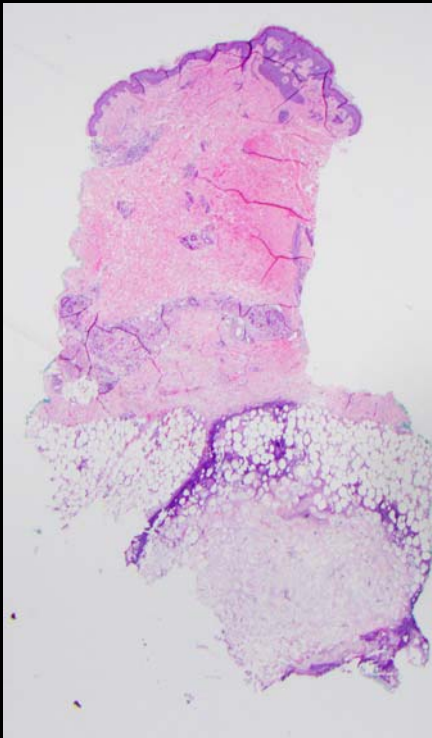

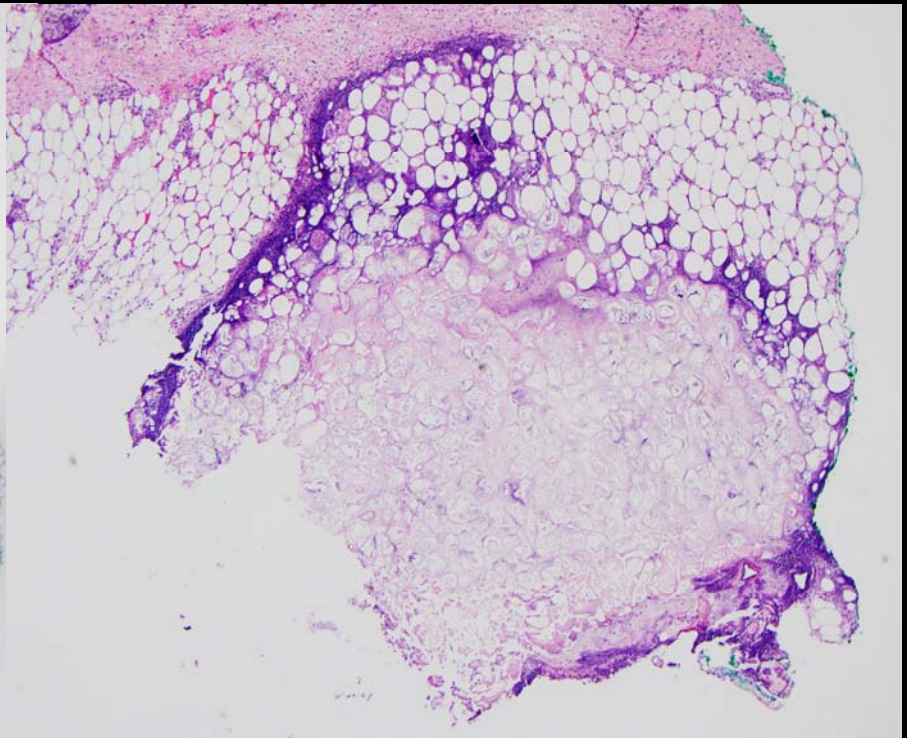

AT THE FOREFRONT
**UChicago
Medicine**

Section of Dermatology

Case #2



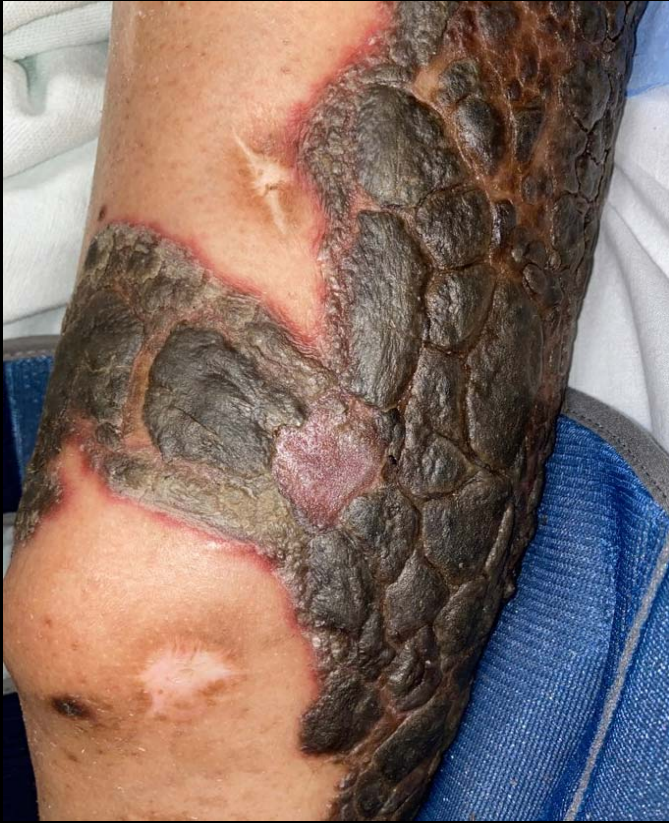

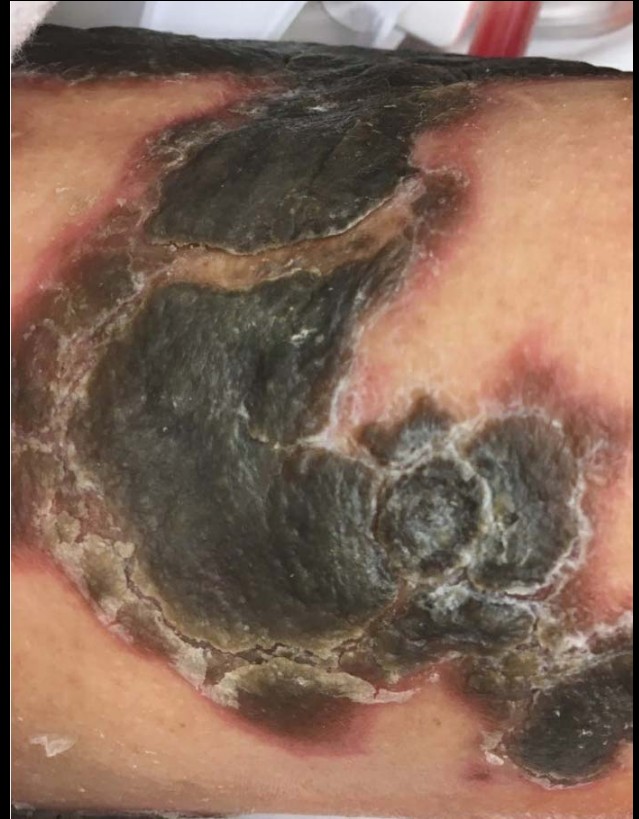

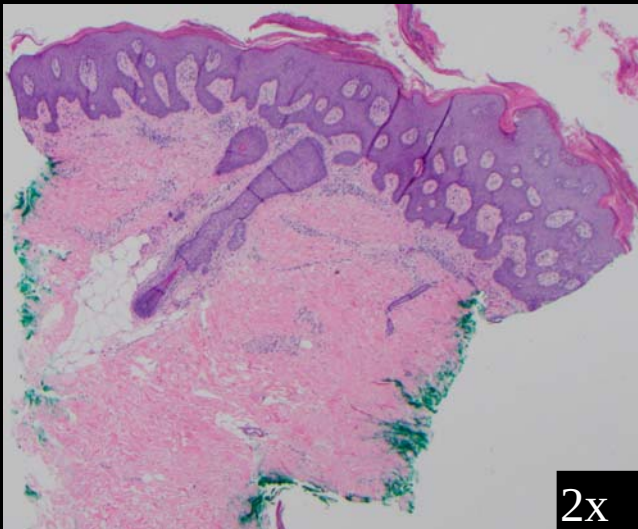

2x



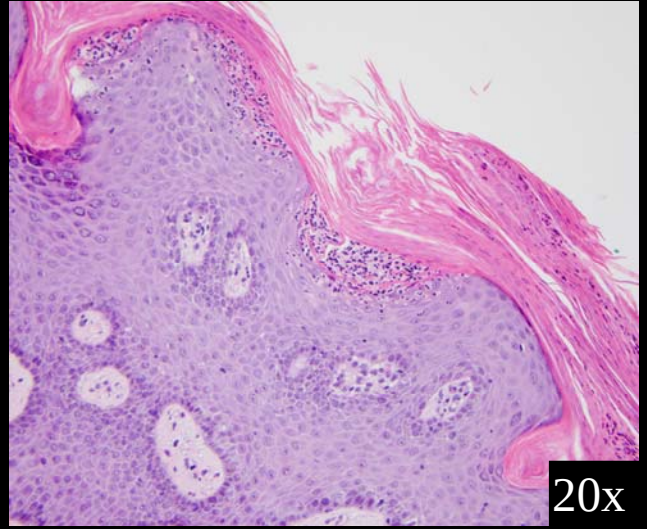

20x



AT THE FOREFRONT
**UChicago
Medicine**

Section of Dermatology

Case #3a



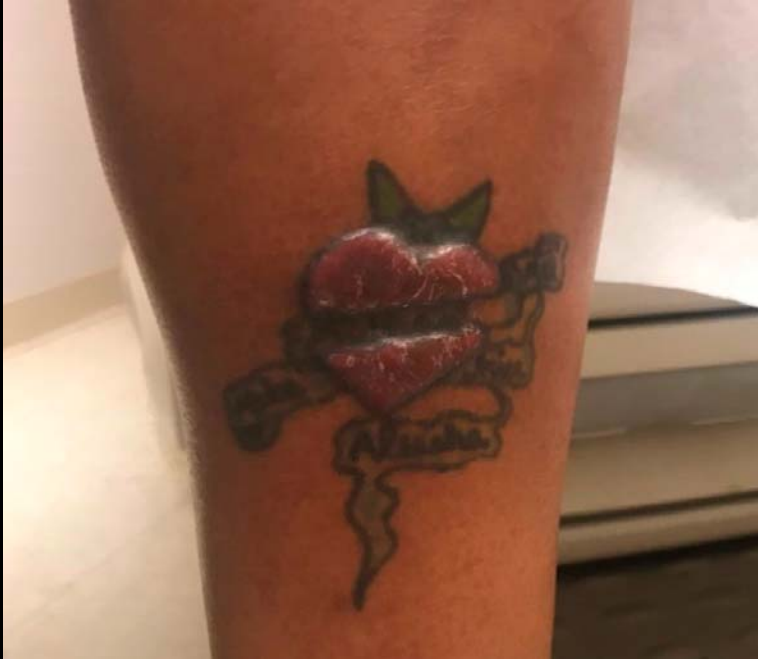

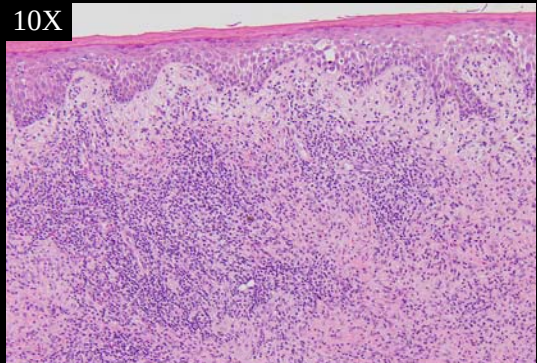

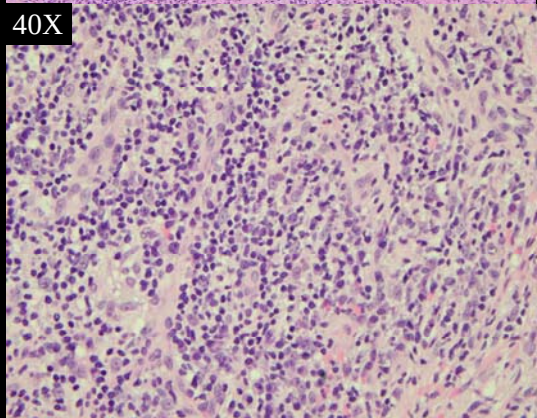

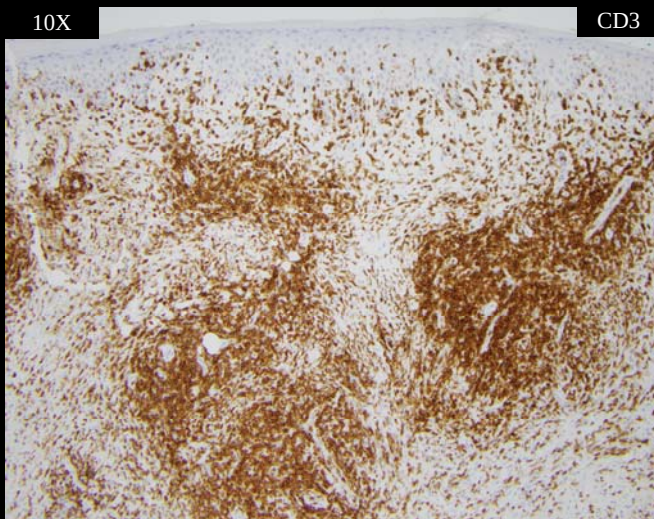

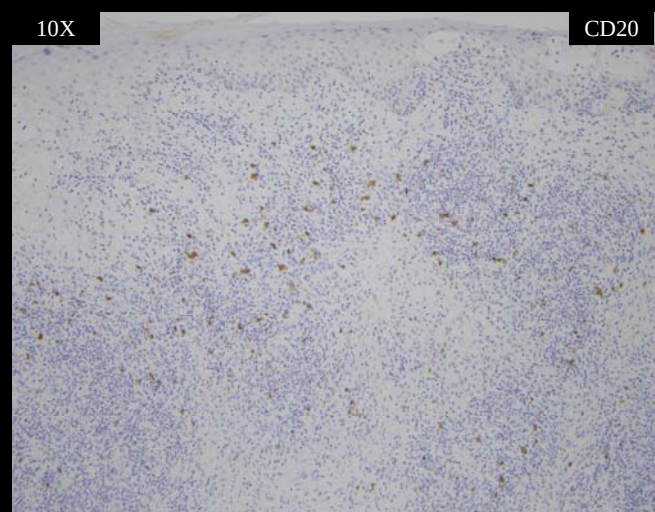

Case #3b



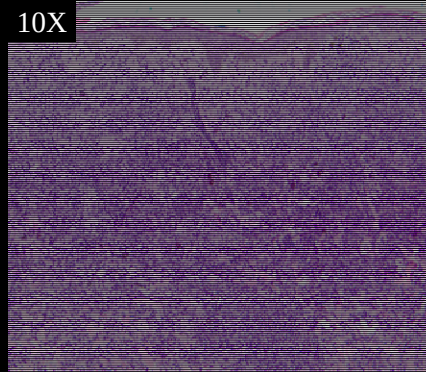

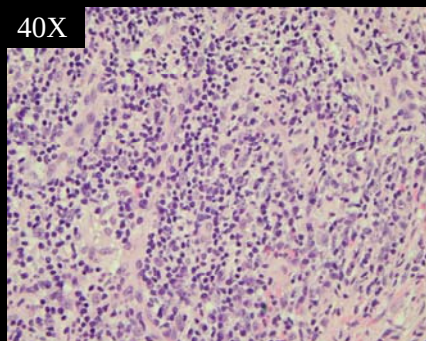

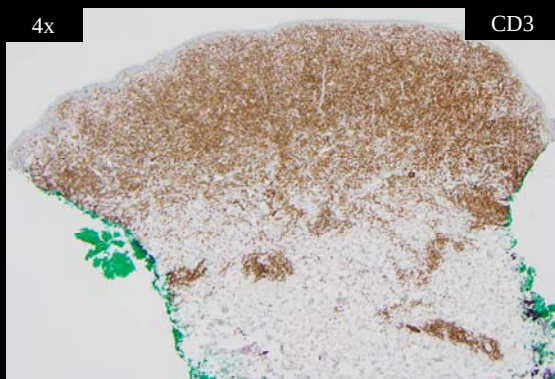

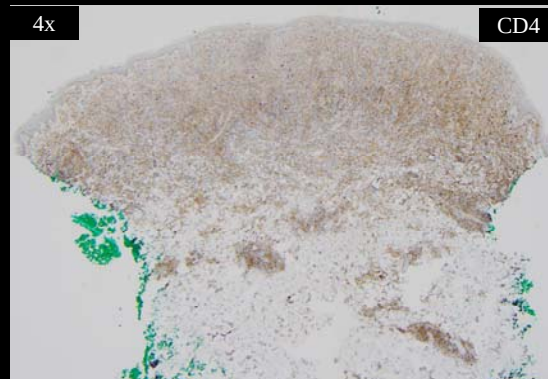

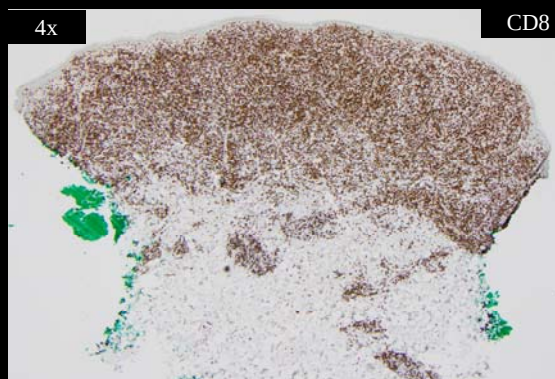

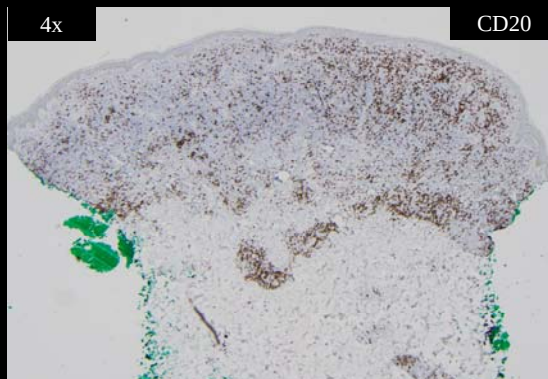

AT THE FOREFRONT
**UChicago
Medicine**

Section of Dermatology

Case #4

4x



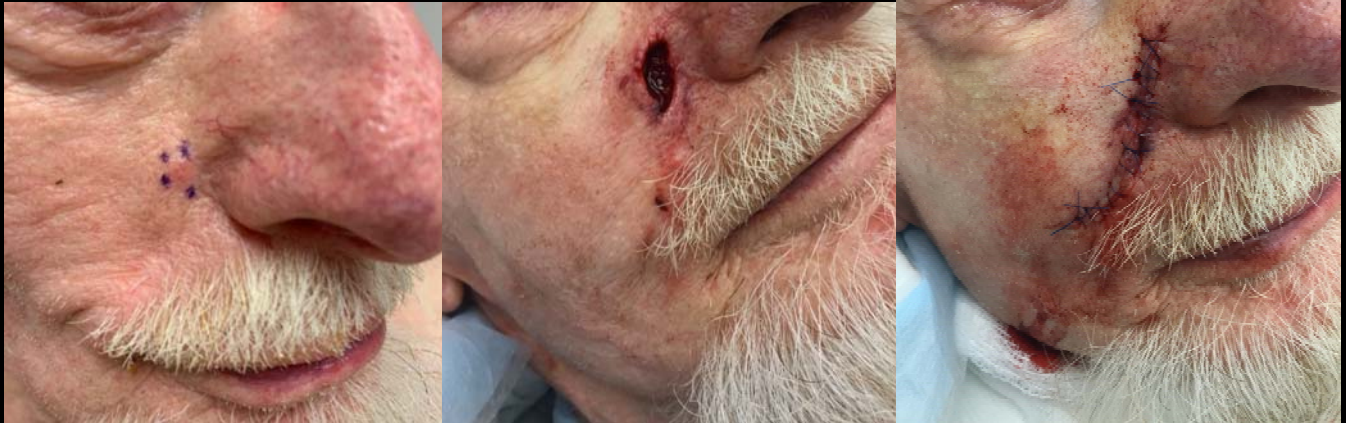

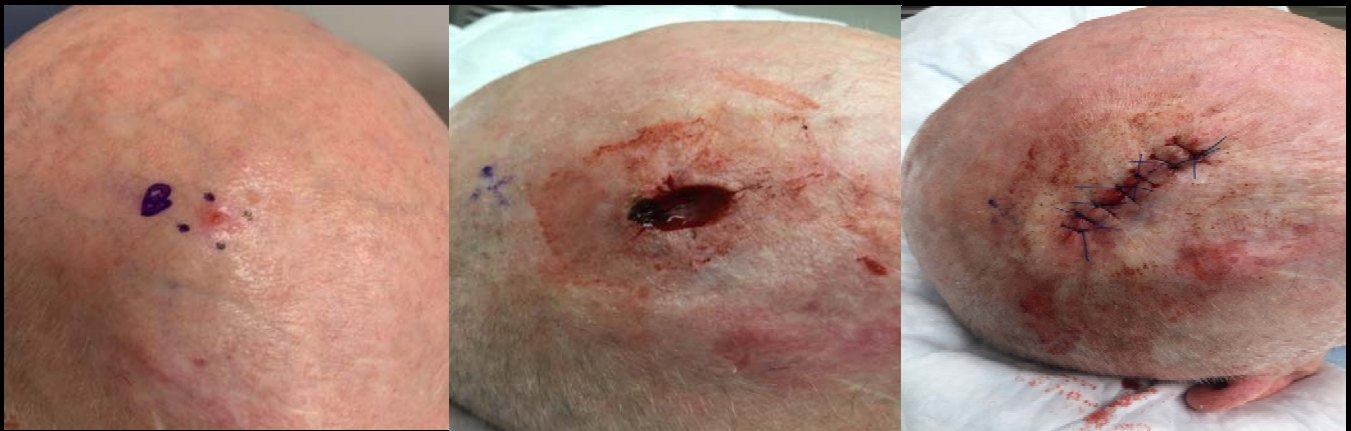

Patient B

AT THE FOREFRONT

**UChicago
Medicine**

Section of Dermatology

Case #5



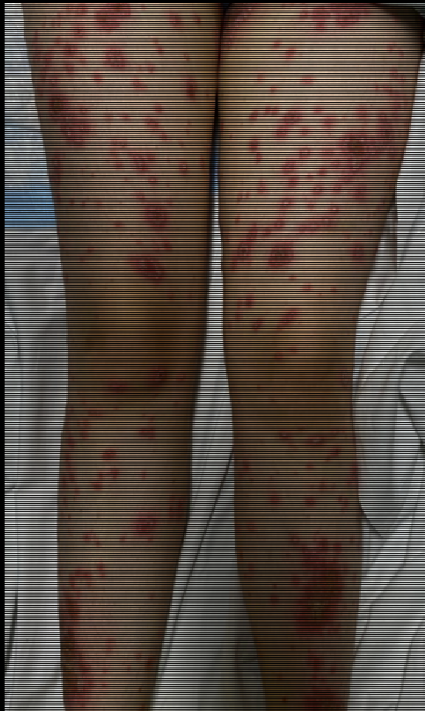

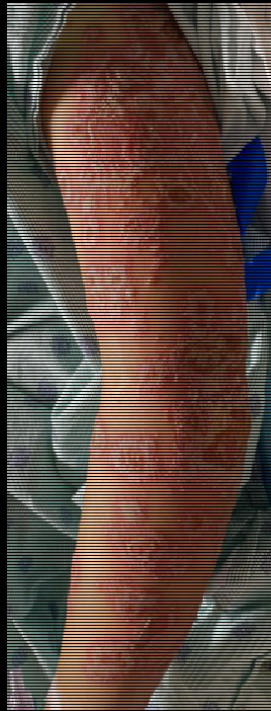

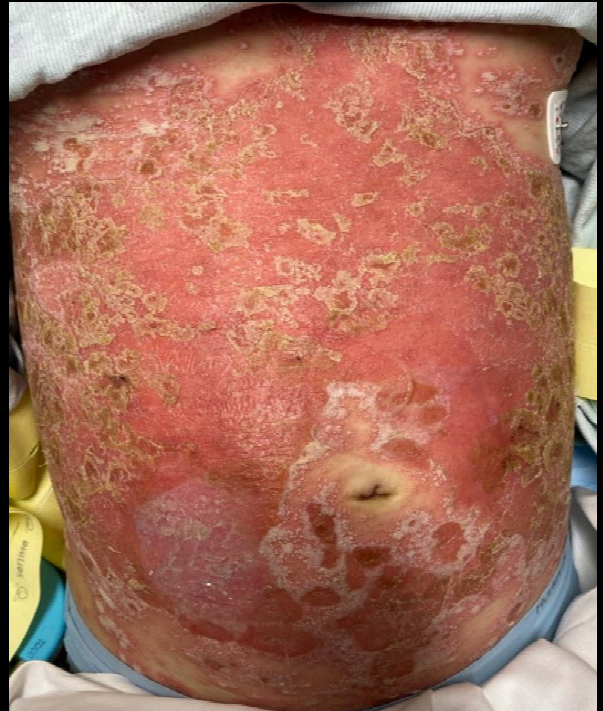

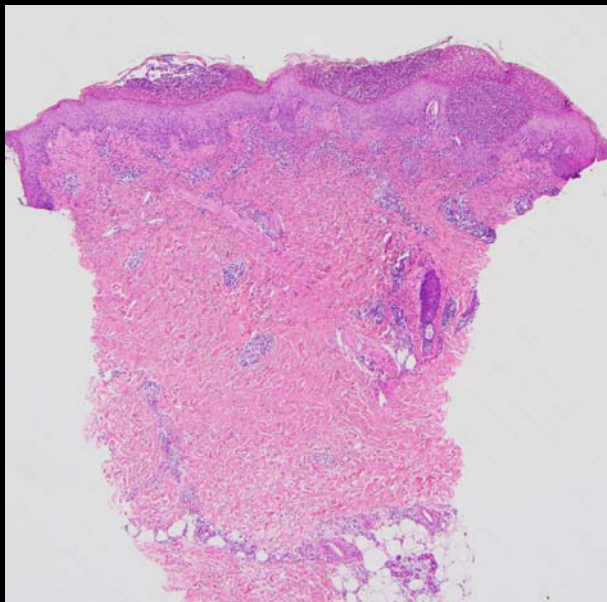

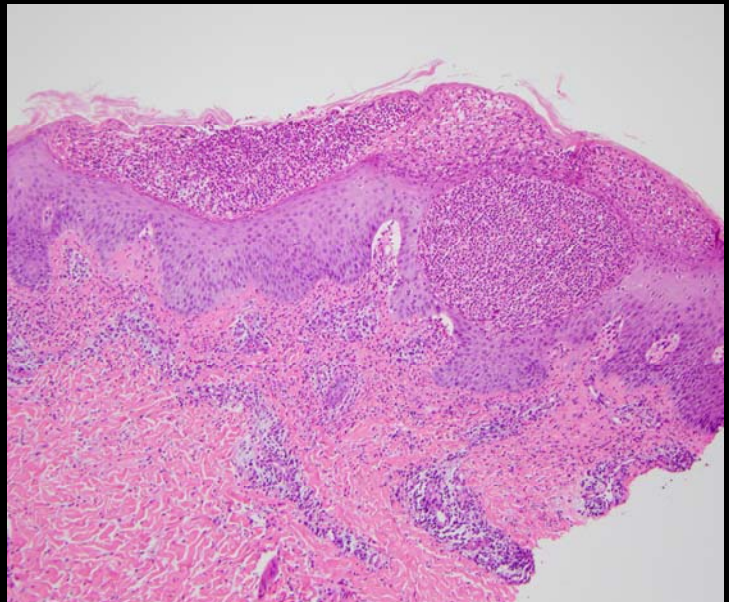

AT THE FOREFRONT
**UChicago
Medicine**

Section of Dermatology

Case #6



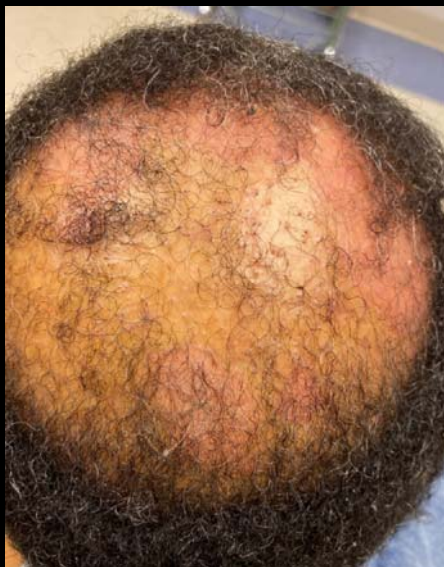

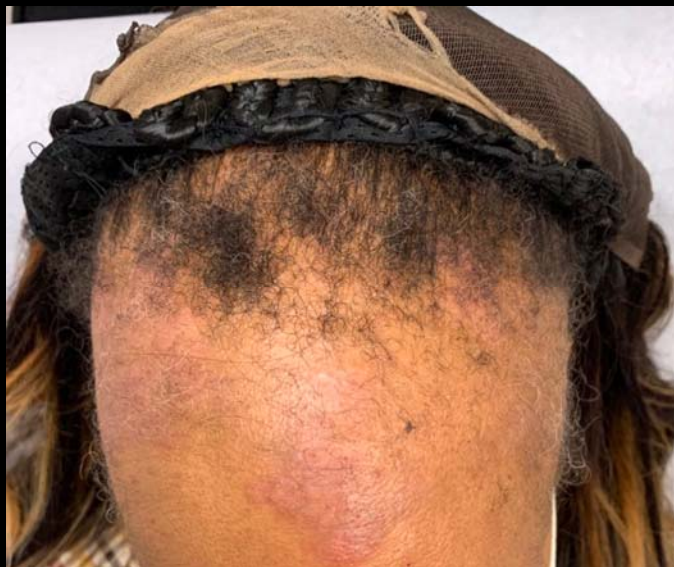

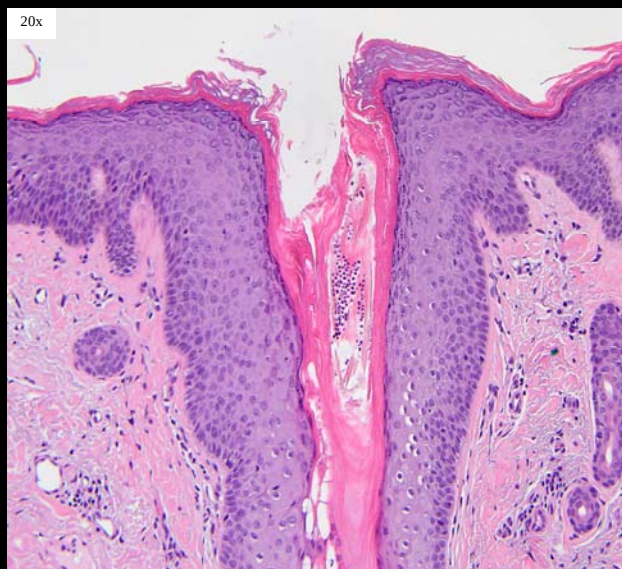

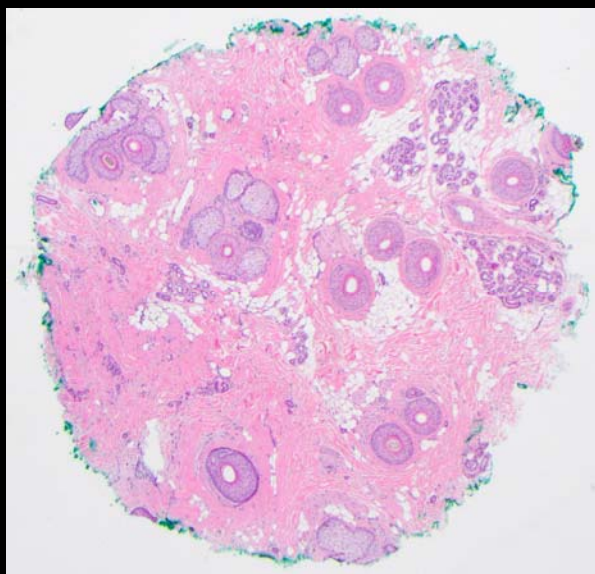

Case #7



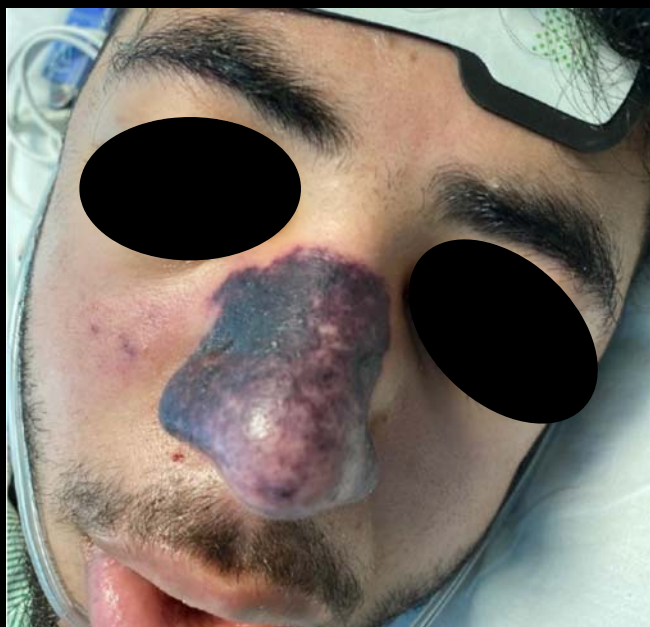

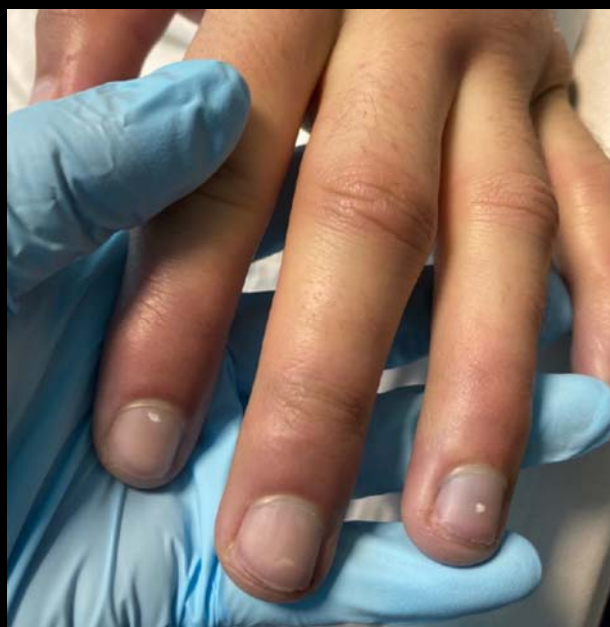

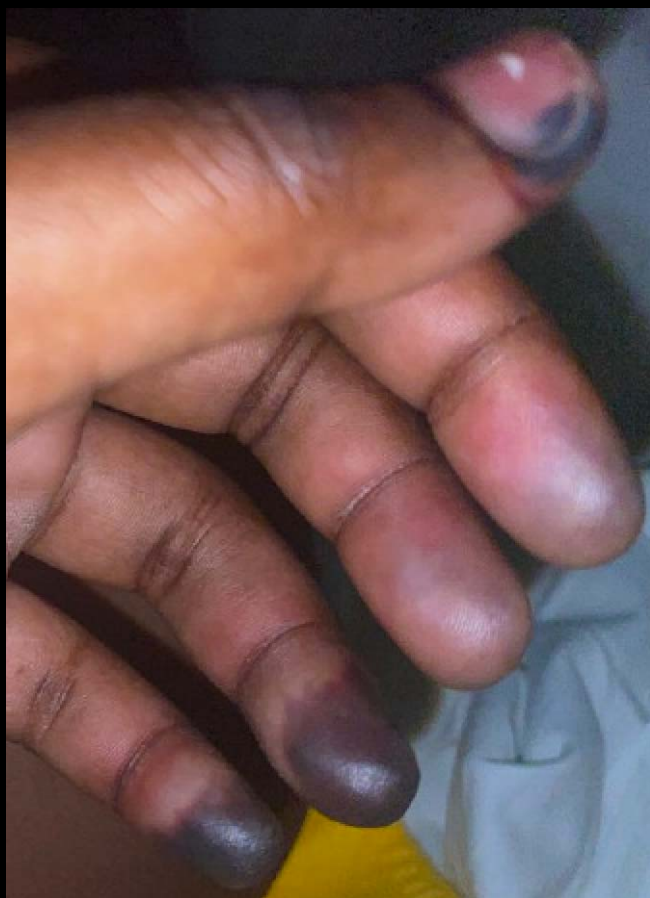

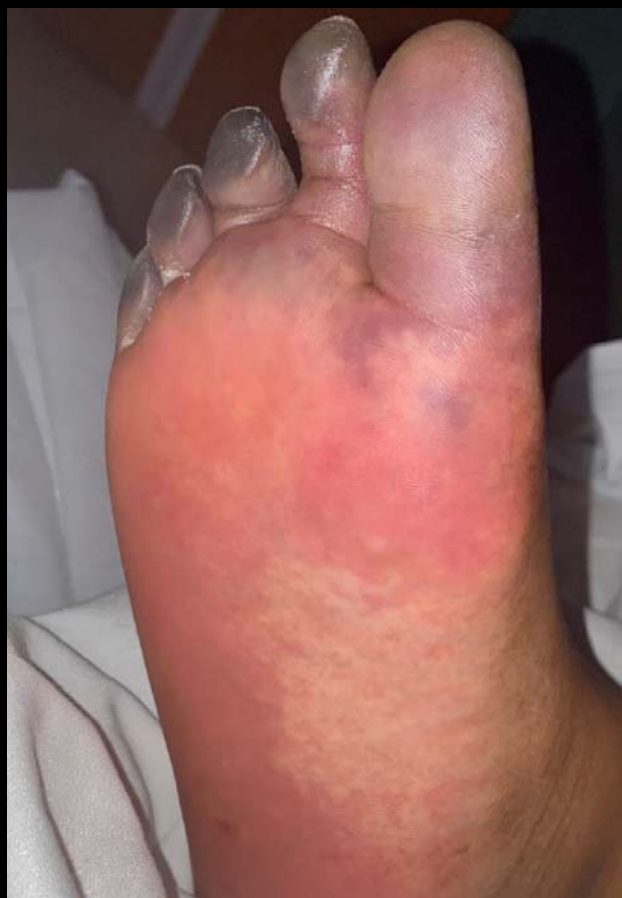

Case #8



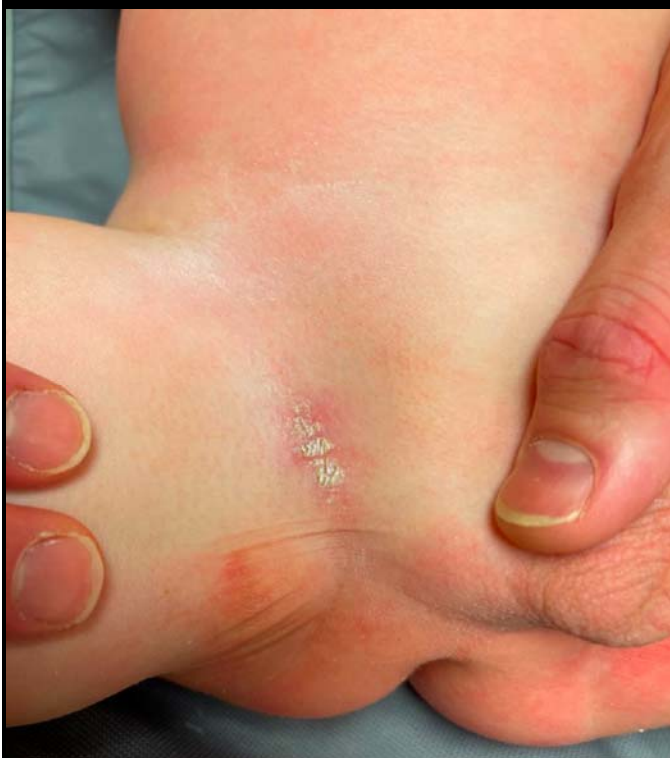

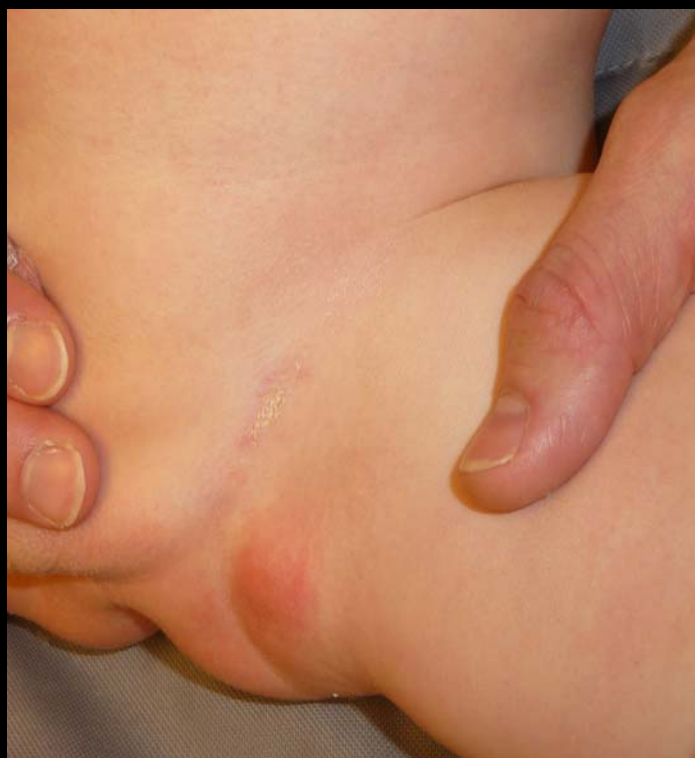

AT THE FOREFRONT
**UChicago
Medicine**

Section of Dermatology

Case #9



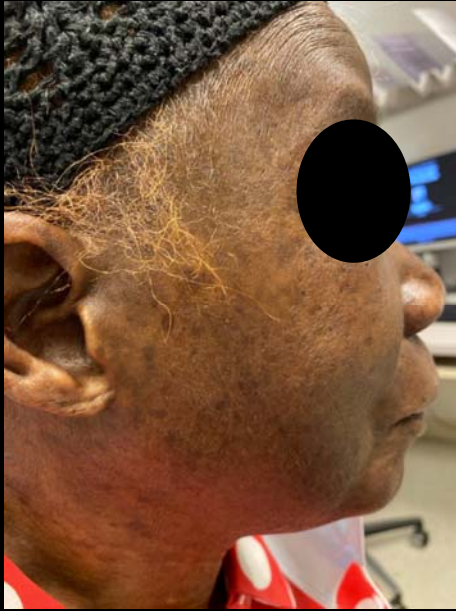

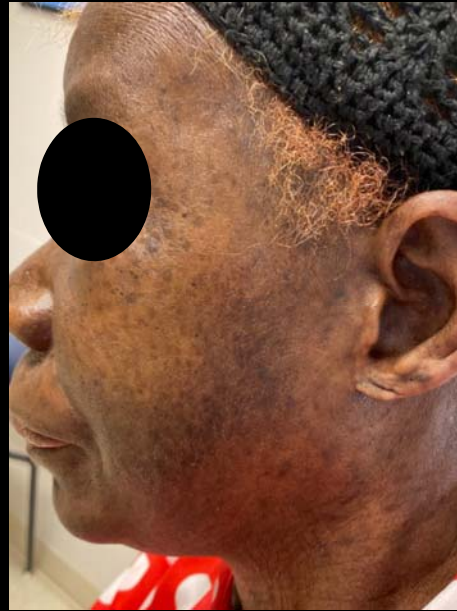

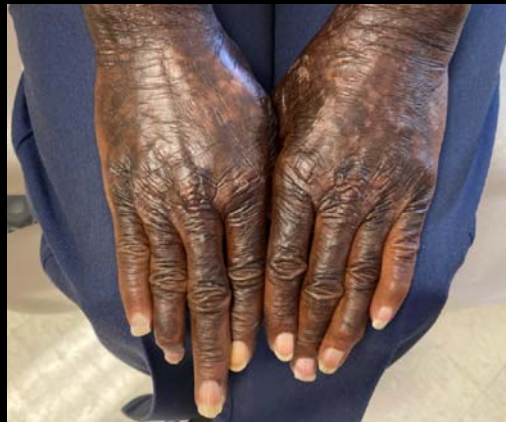

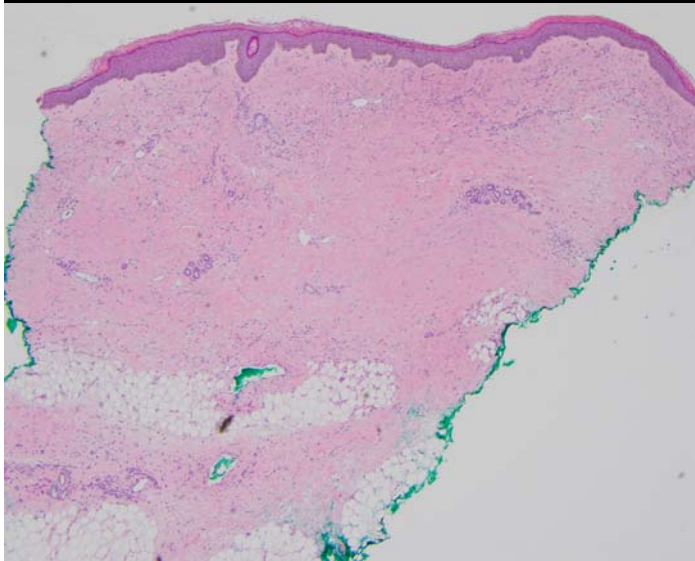

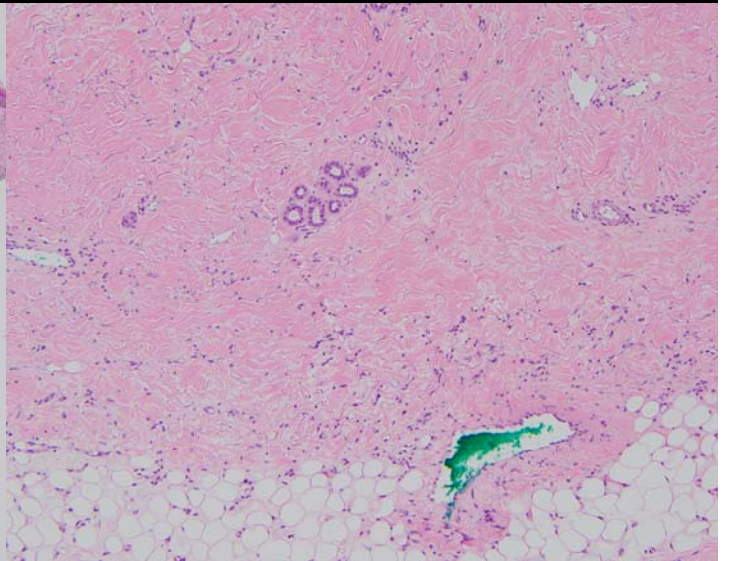

AT THE FOREFRONT
**UChicago
Medicine**

Section of Dermatology

Case #10

