Case #1



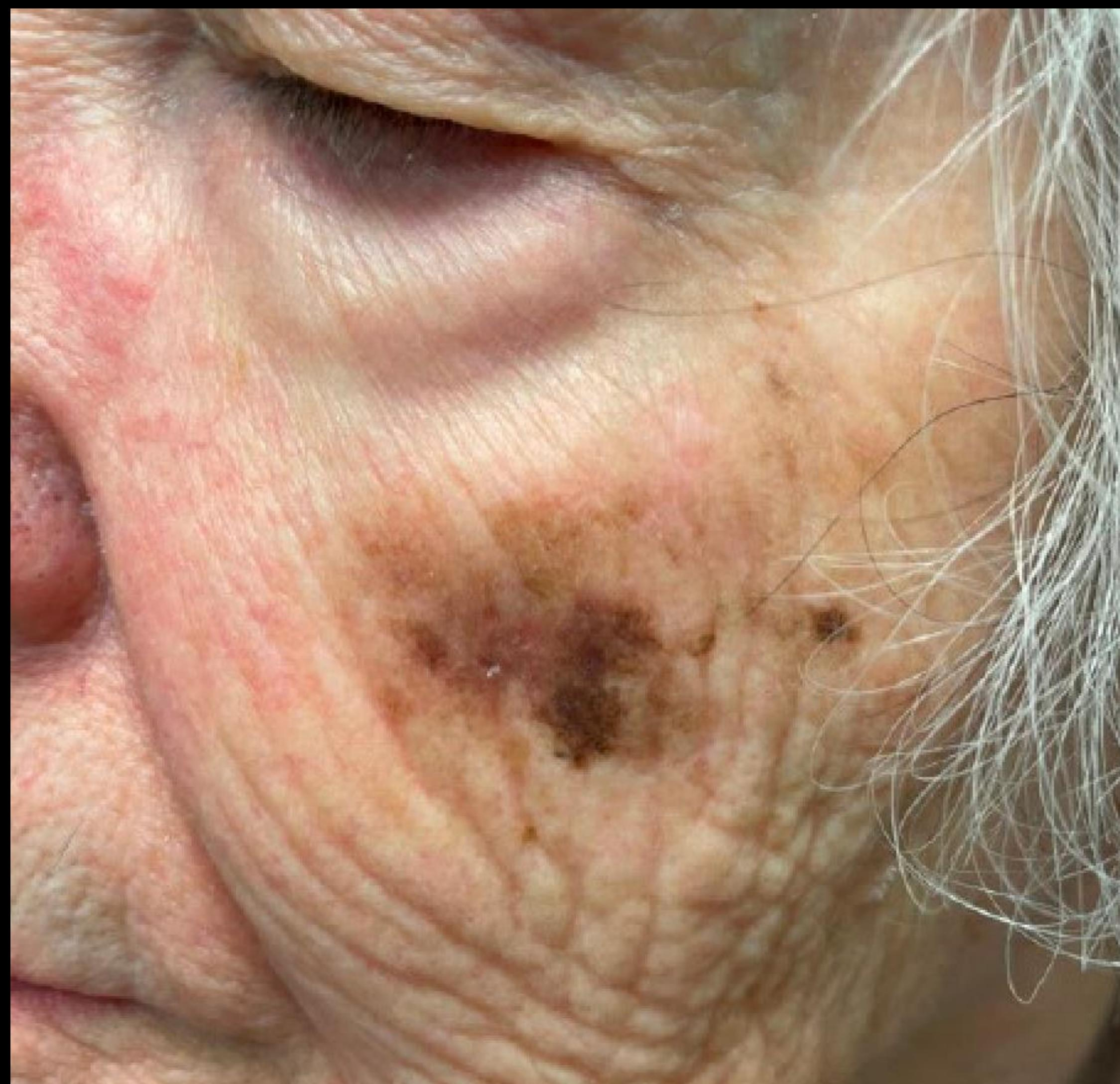

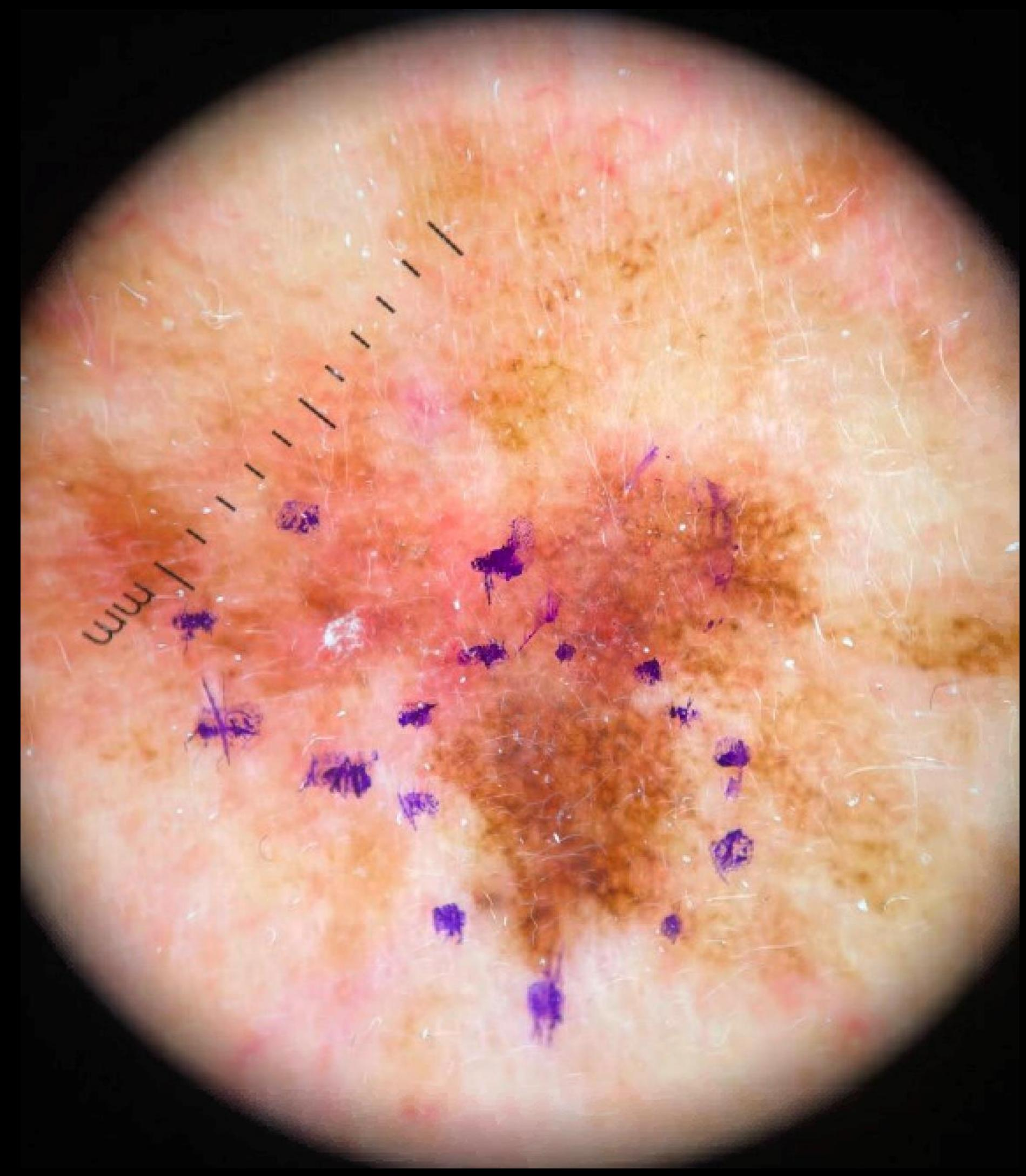

4x



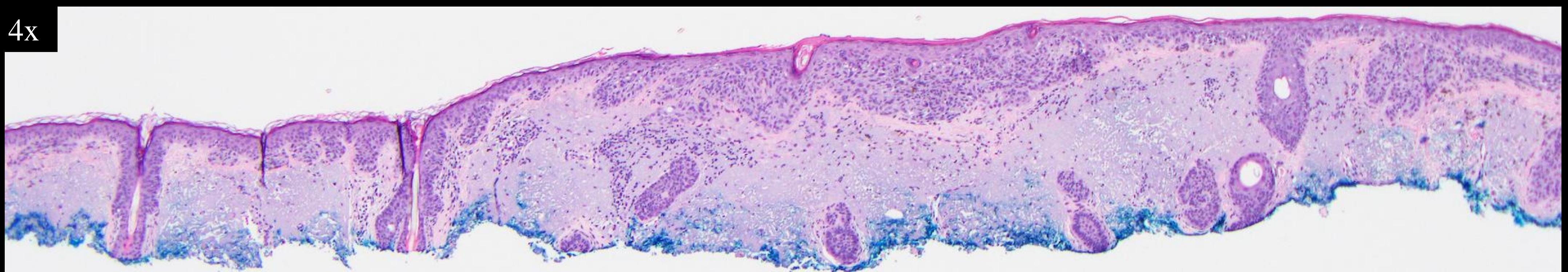

10x, Ki67 and Melan-A



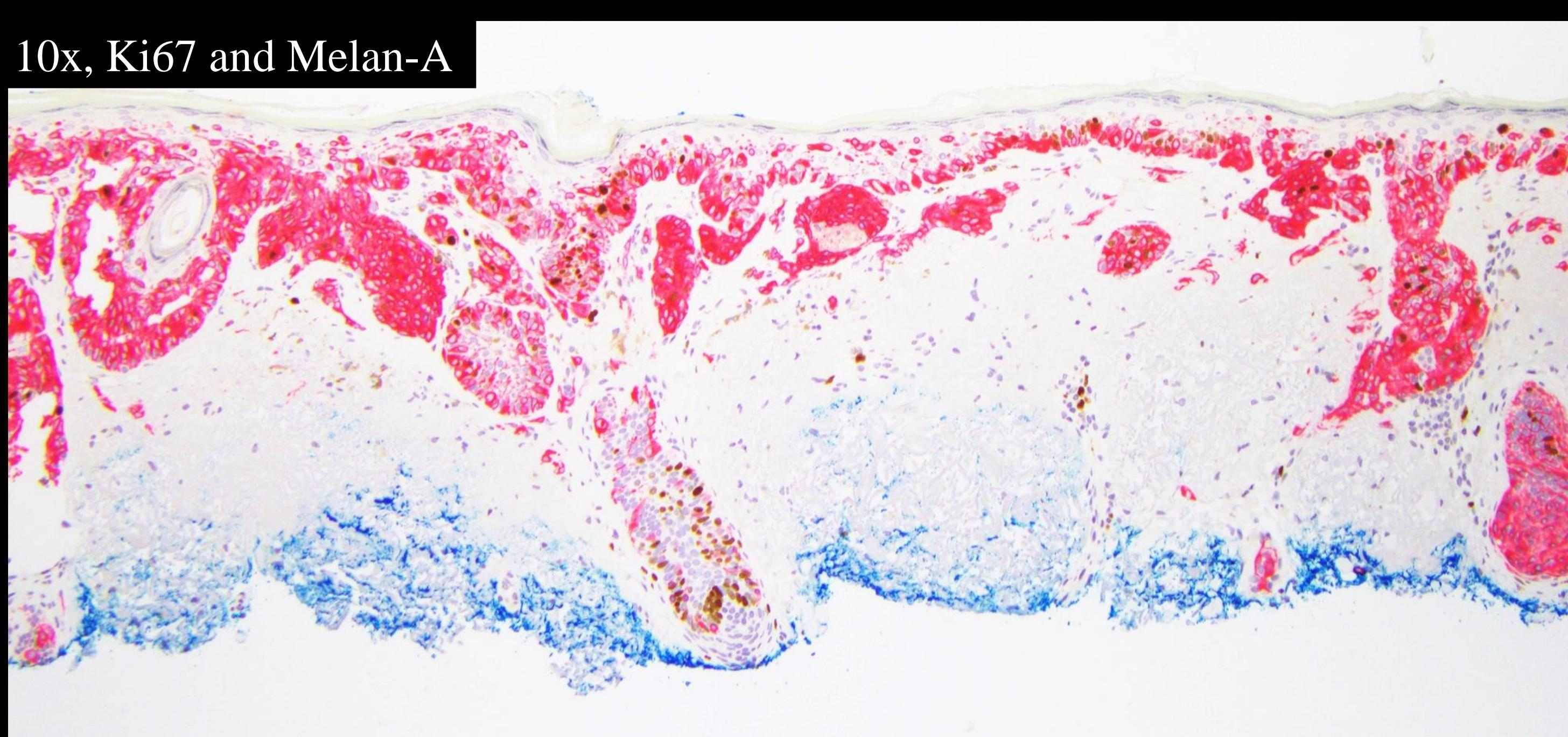

AT THE FOREFRONT

**UChicago
Medicine**

Section of Dermatology

Case #2

4x



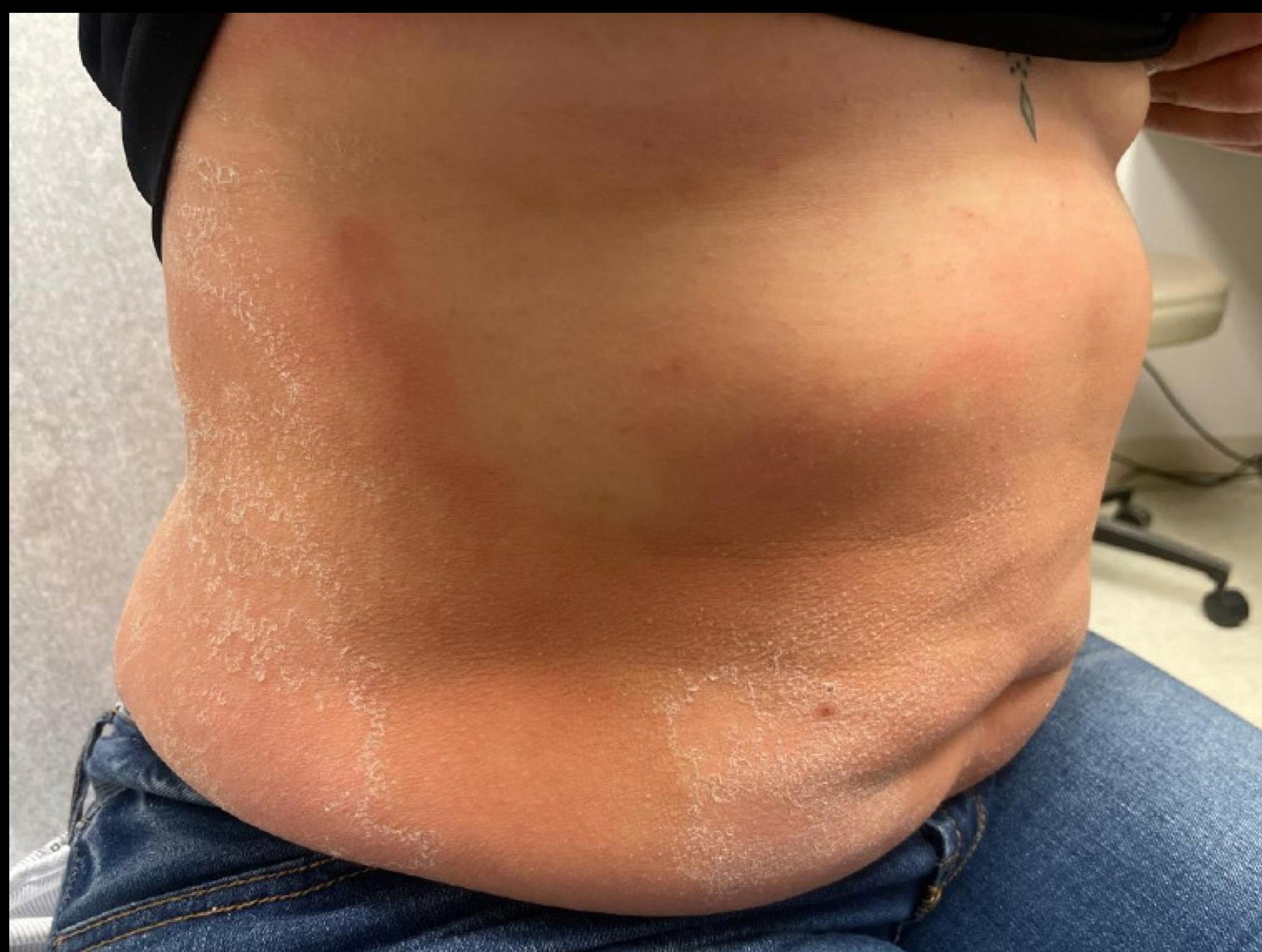

40x



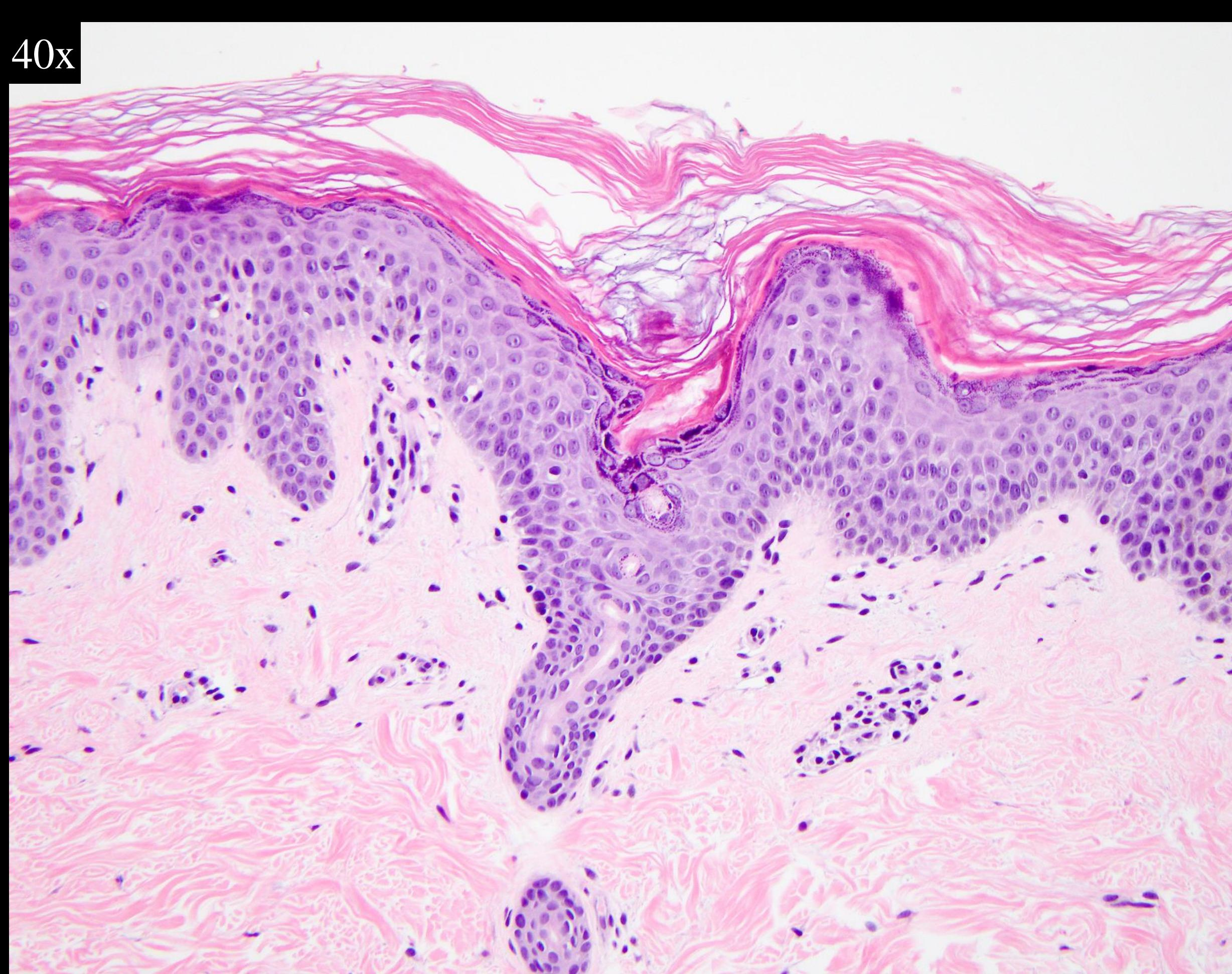

AT THE FOREFRONT

**UChicago
Medicine**

Section of Dermatology

Case #3

Case 3-A



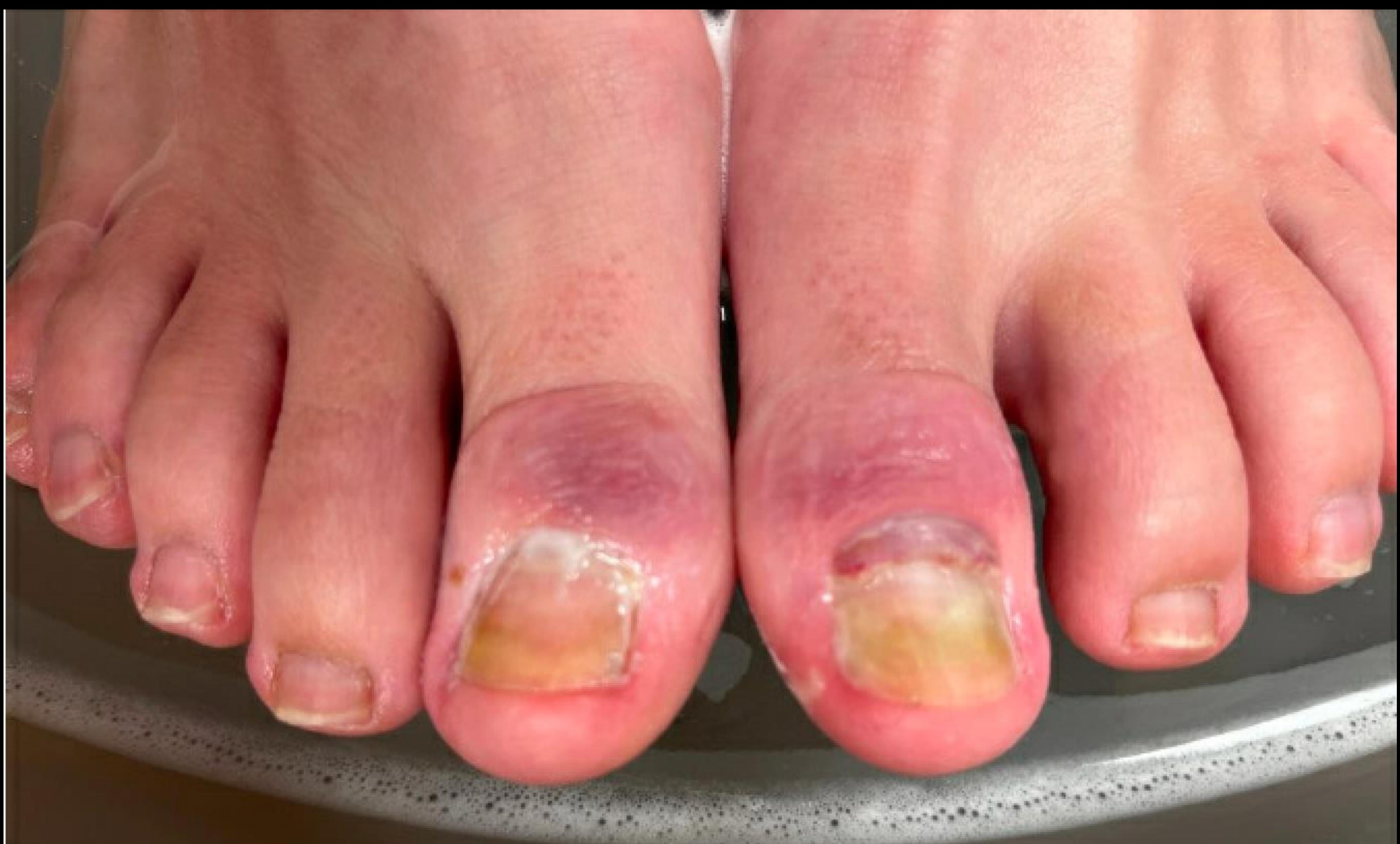

Case 3-B

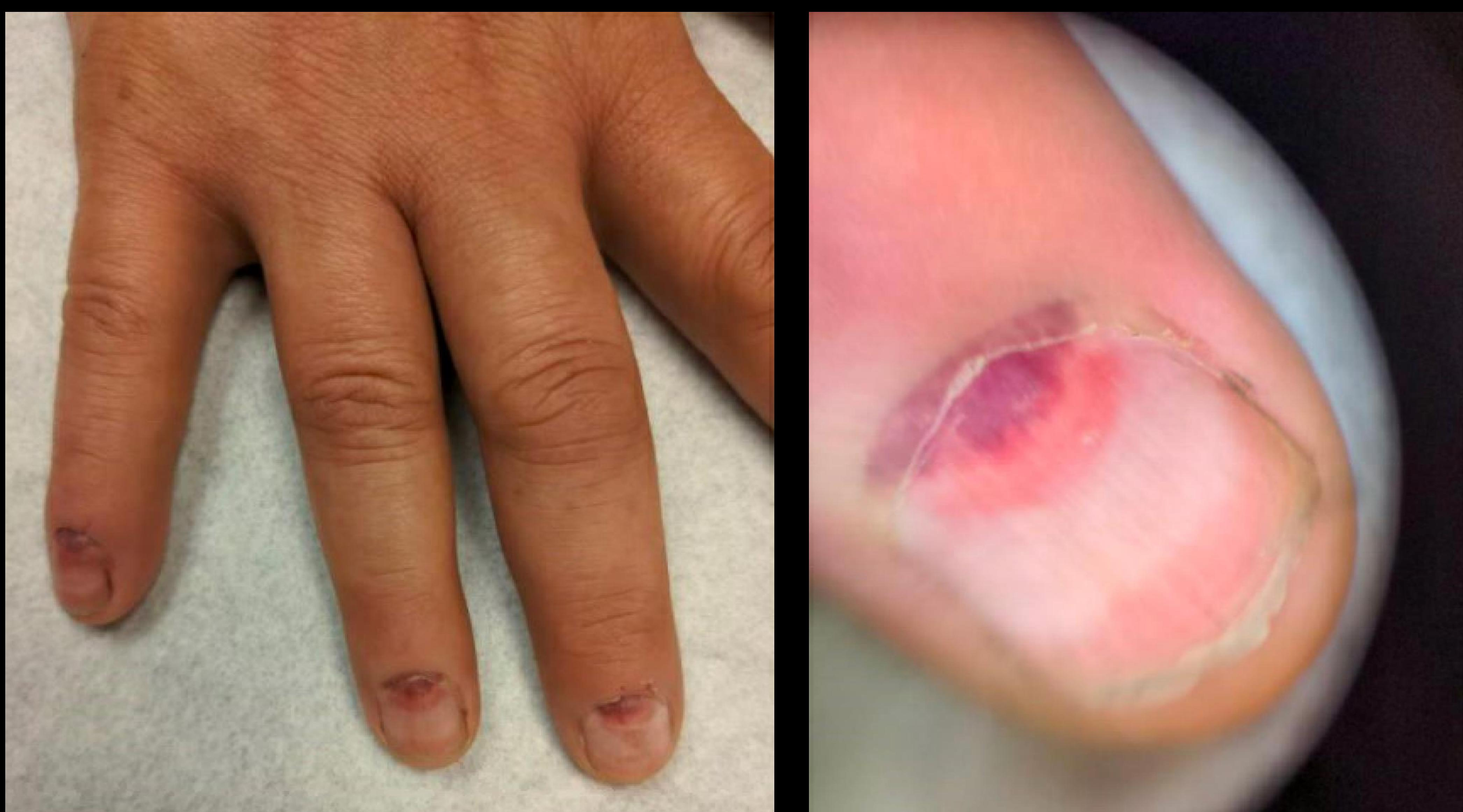

AT THE FOREFRONT

**UChicago
Medicine**

Section of Dermatology

Case #4

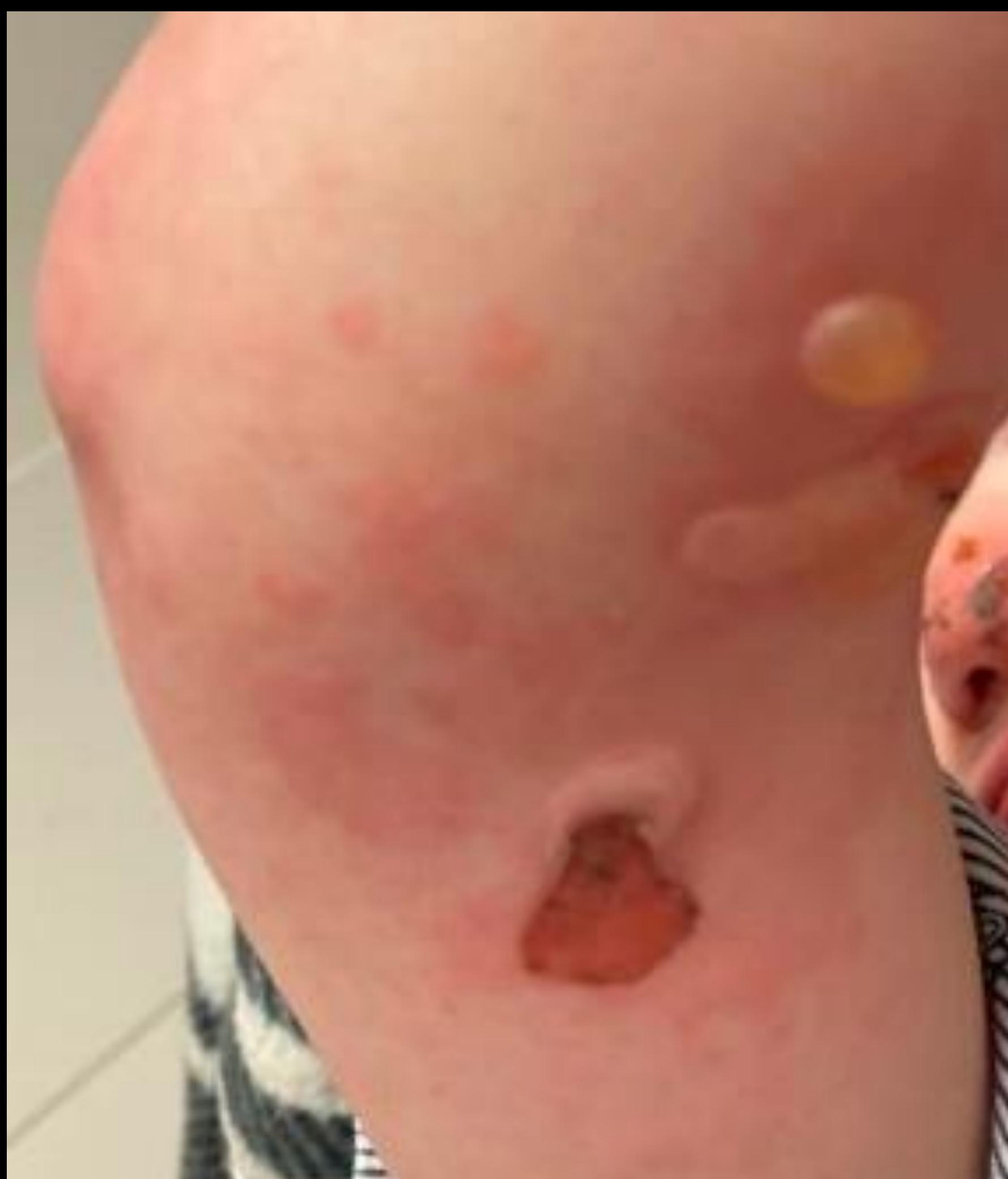

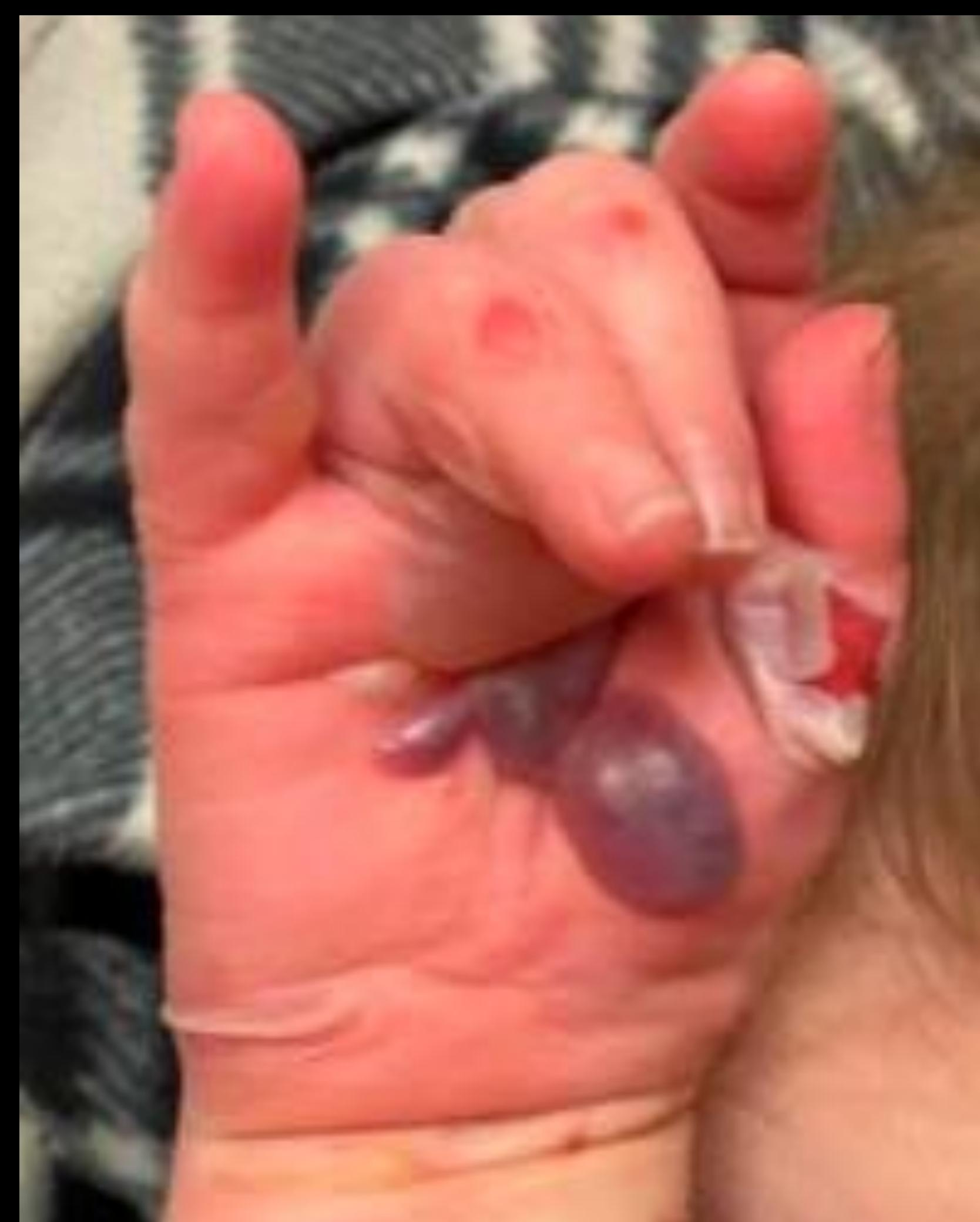

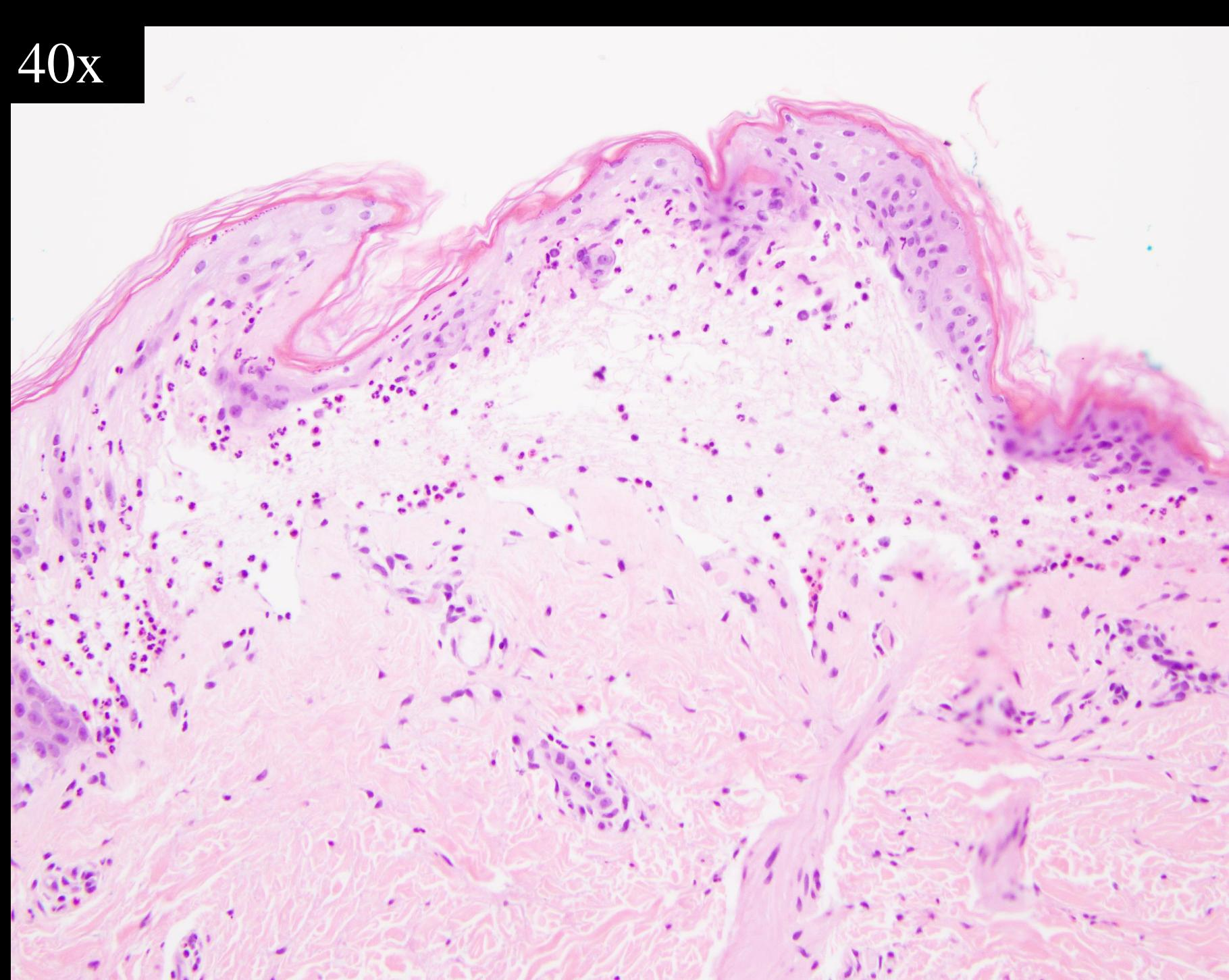

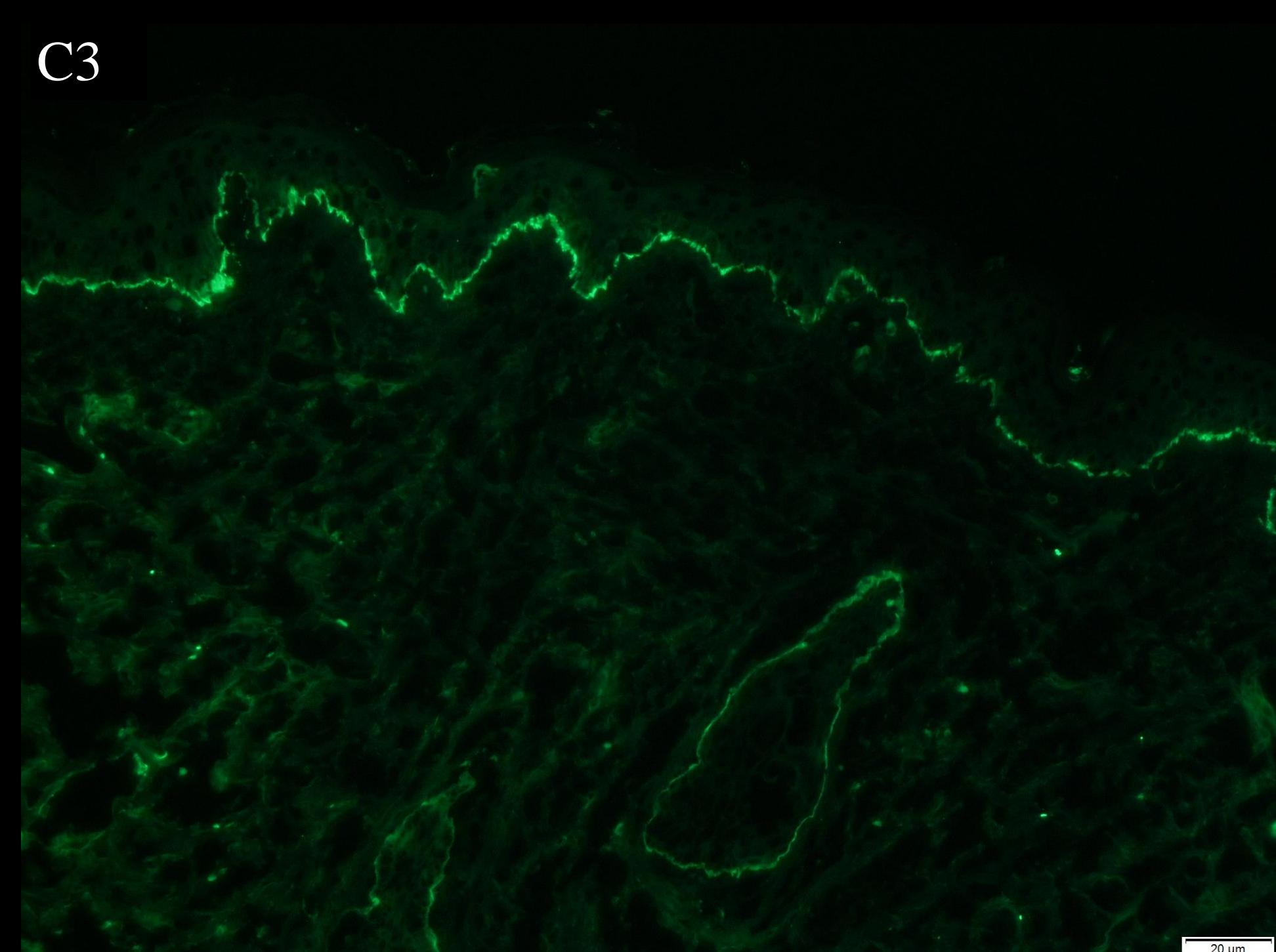

AT THE FOREFRONT

UChicago
Medicine

Section of Dermatology

Case #5



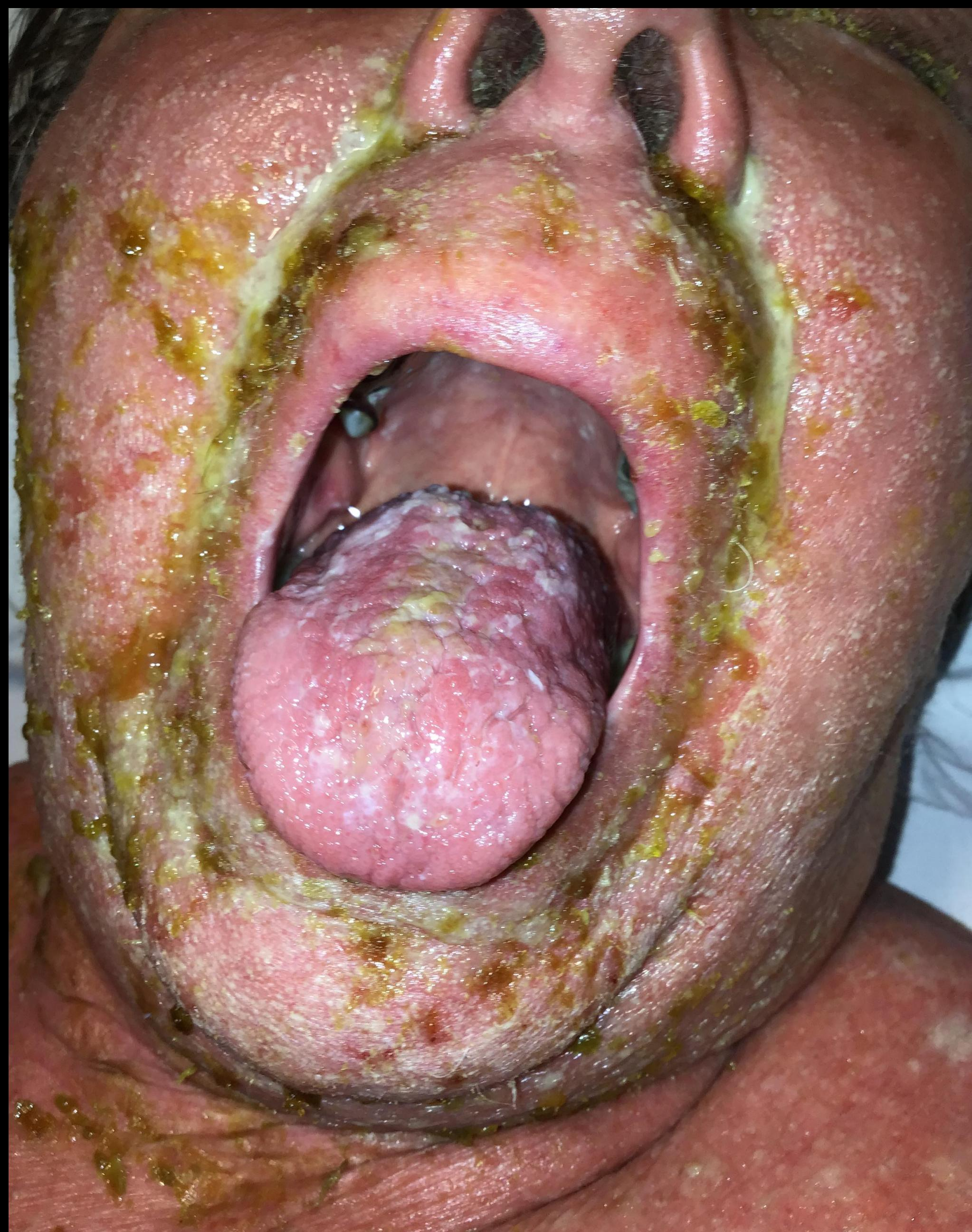

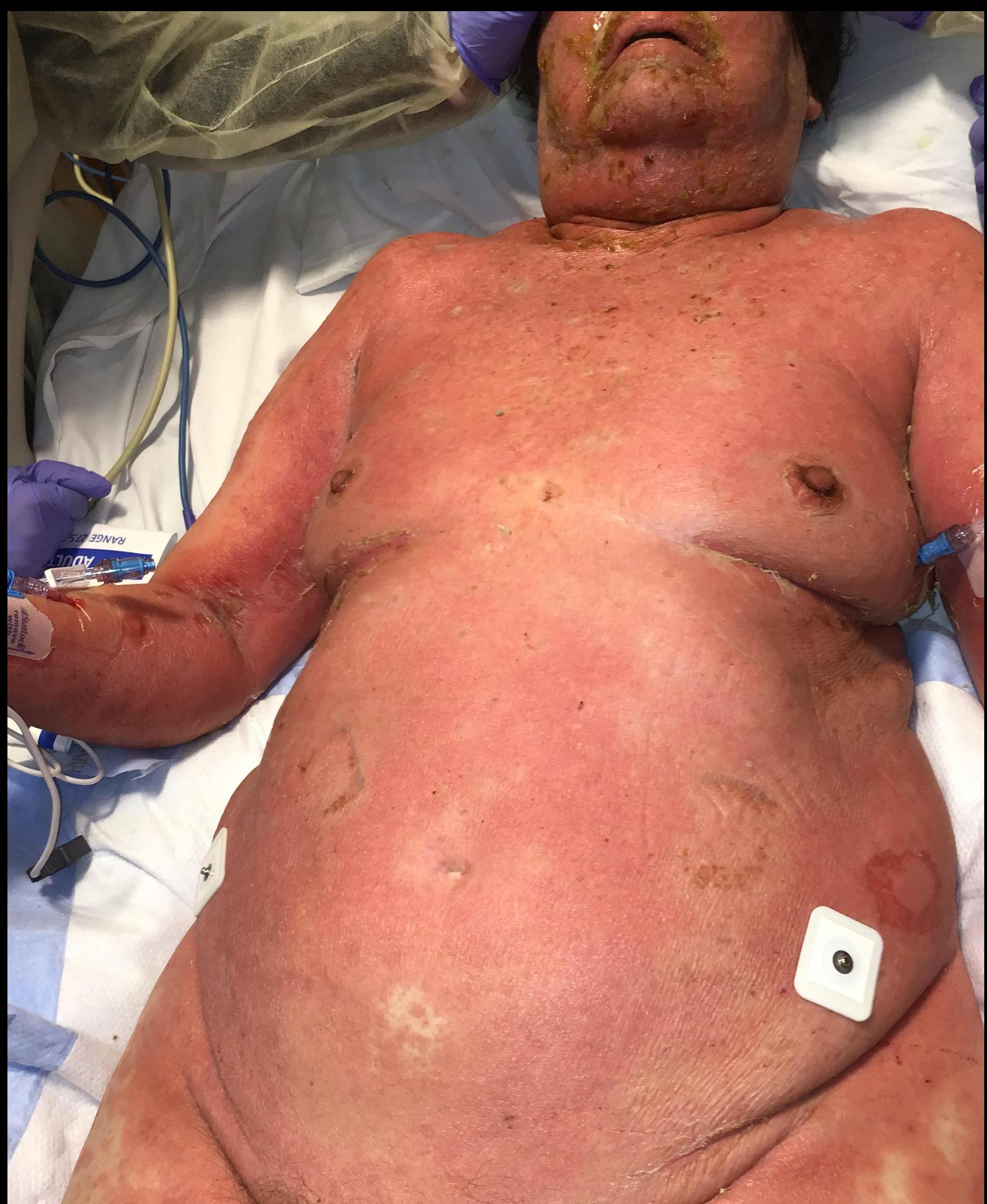

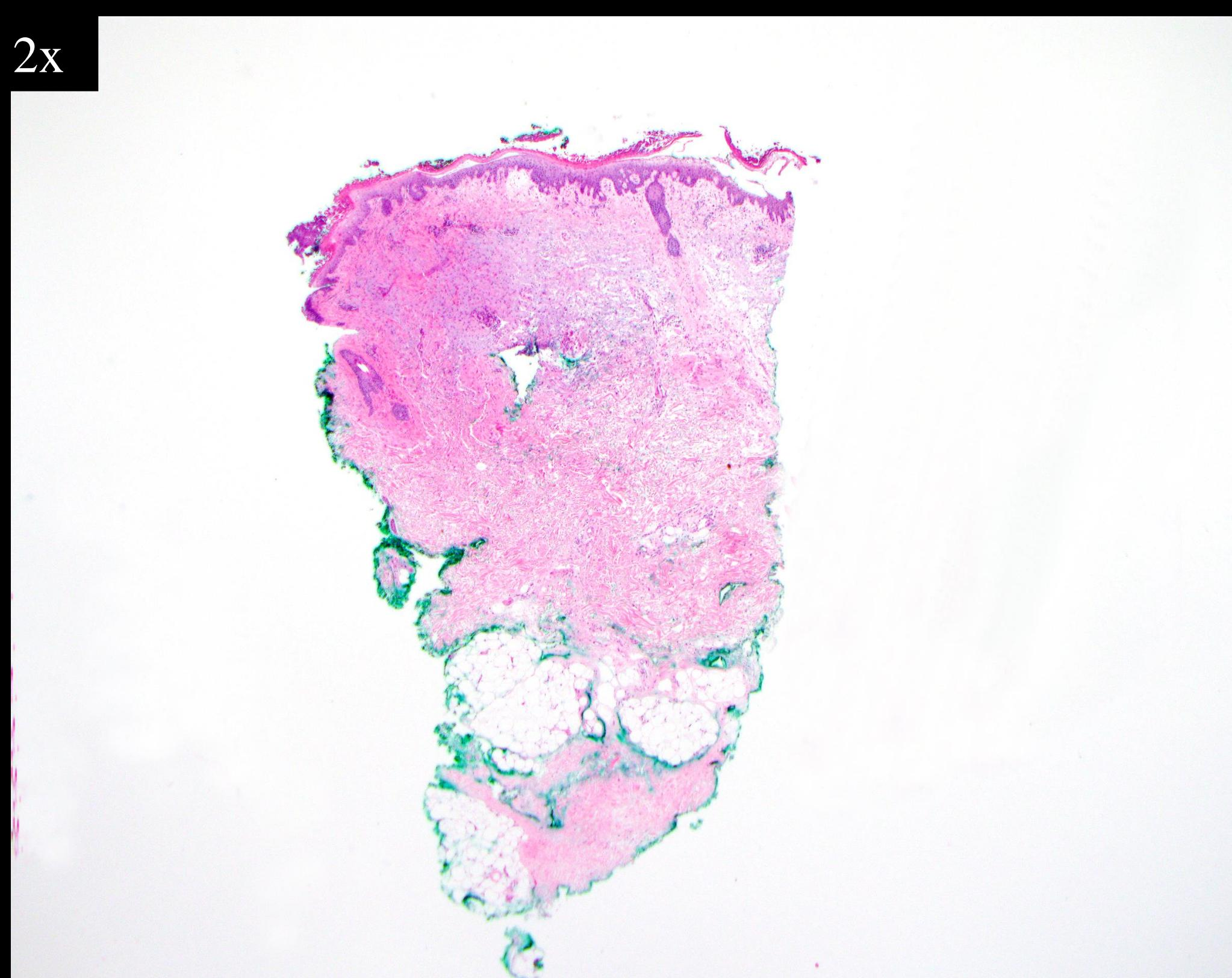

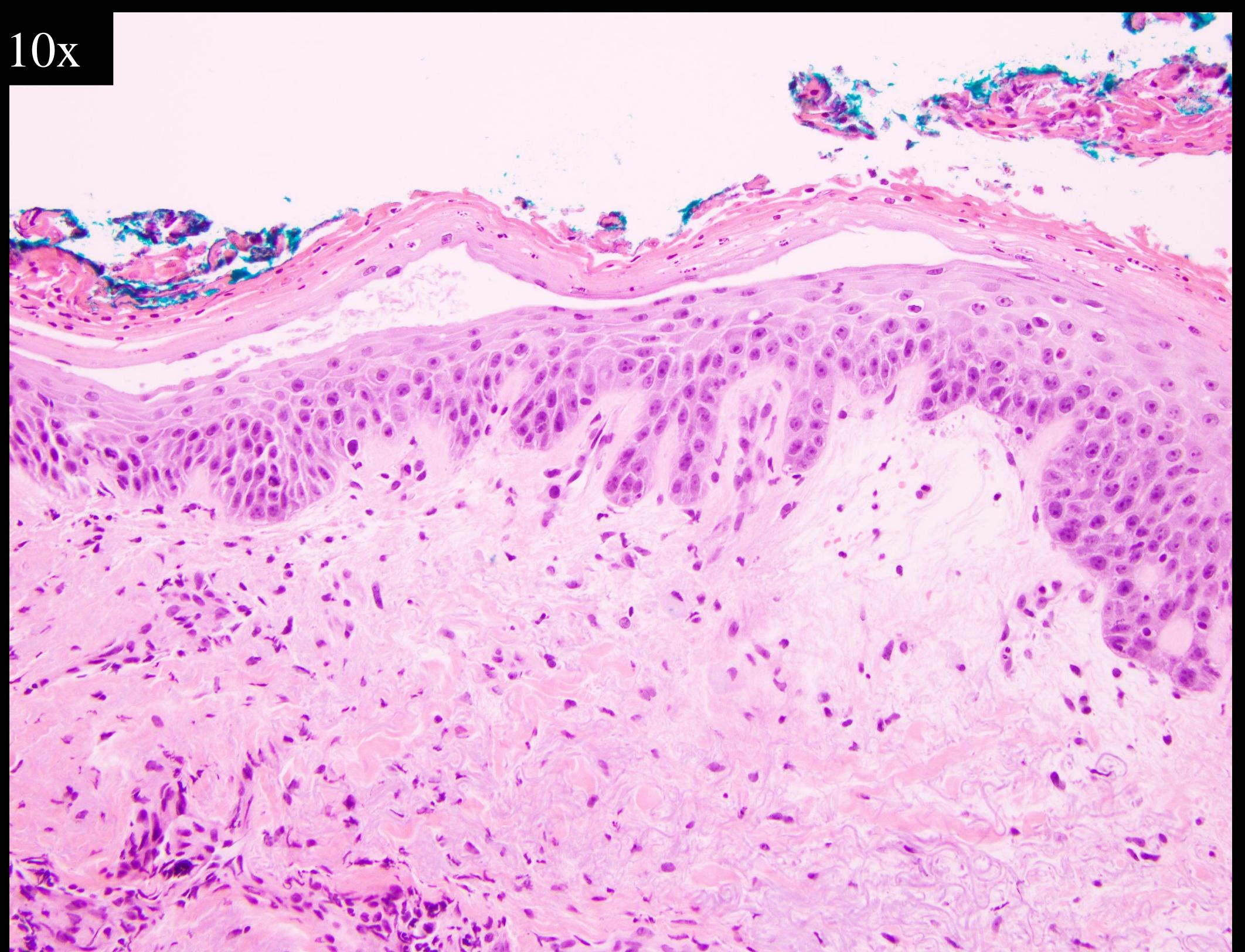

Case #6



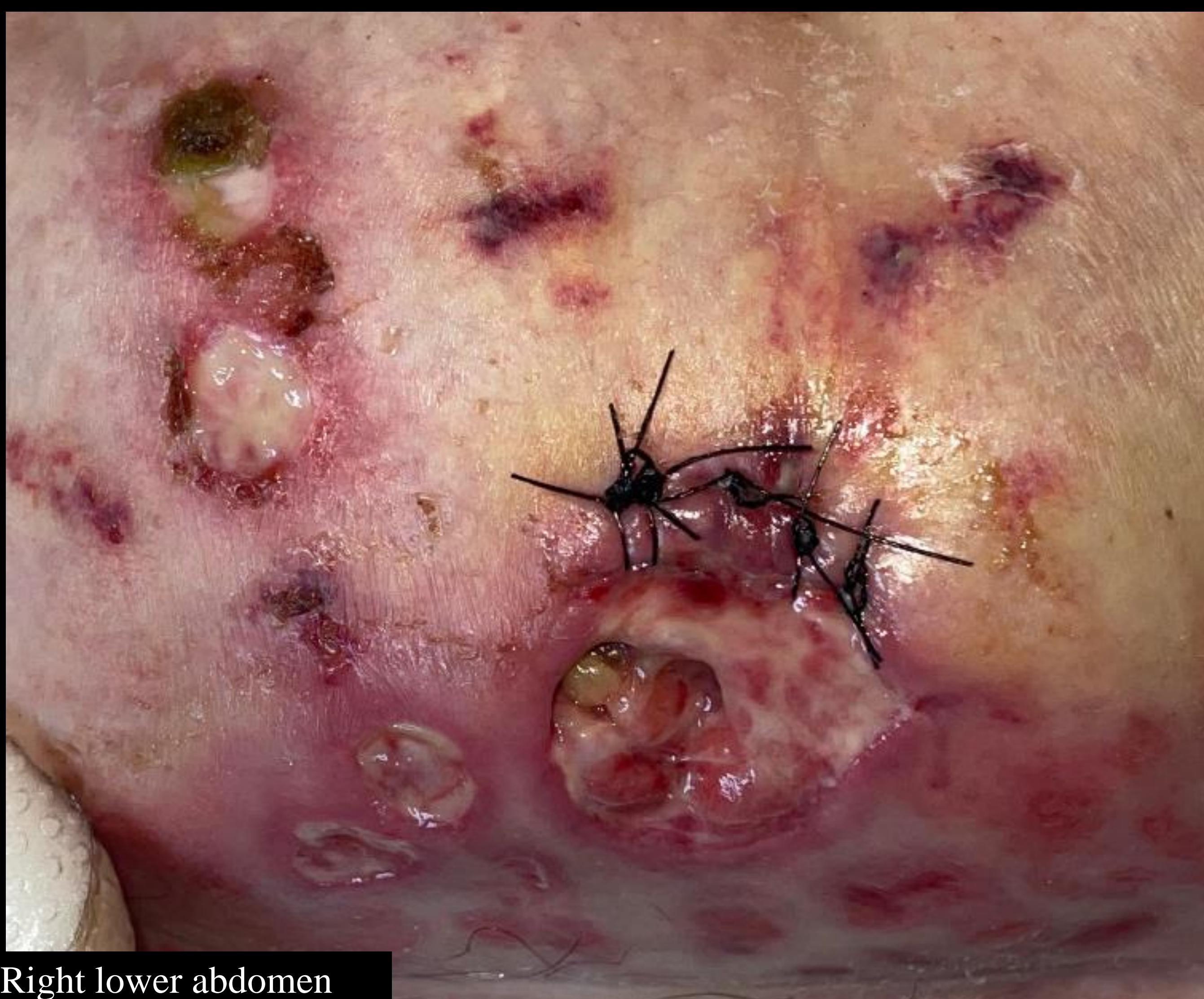

Right lower abdomen

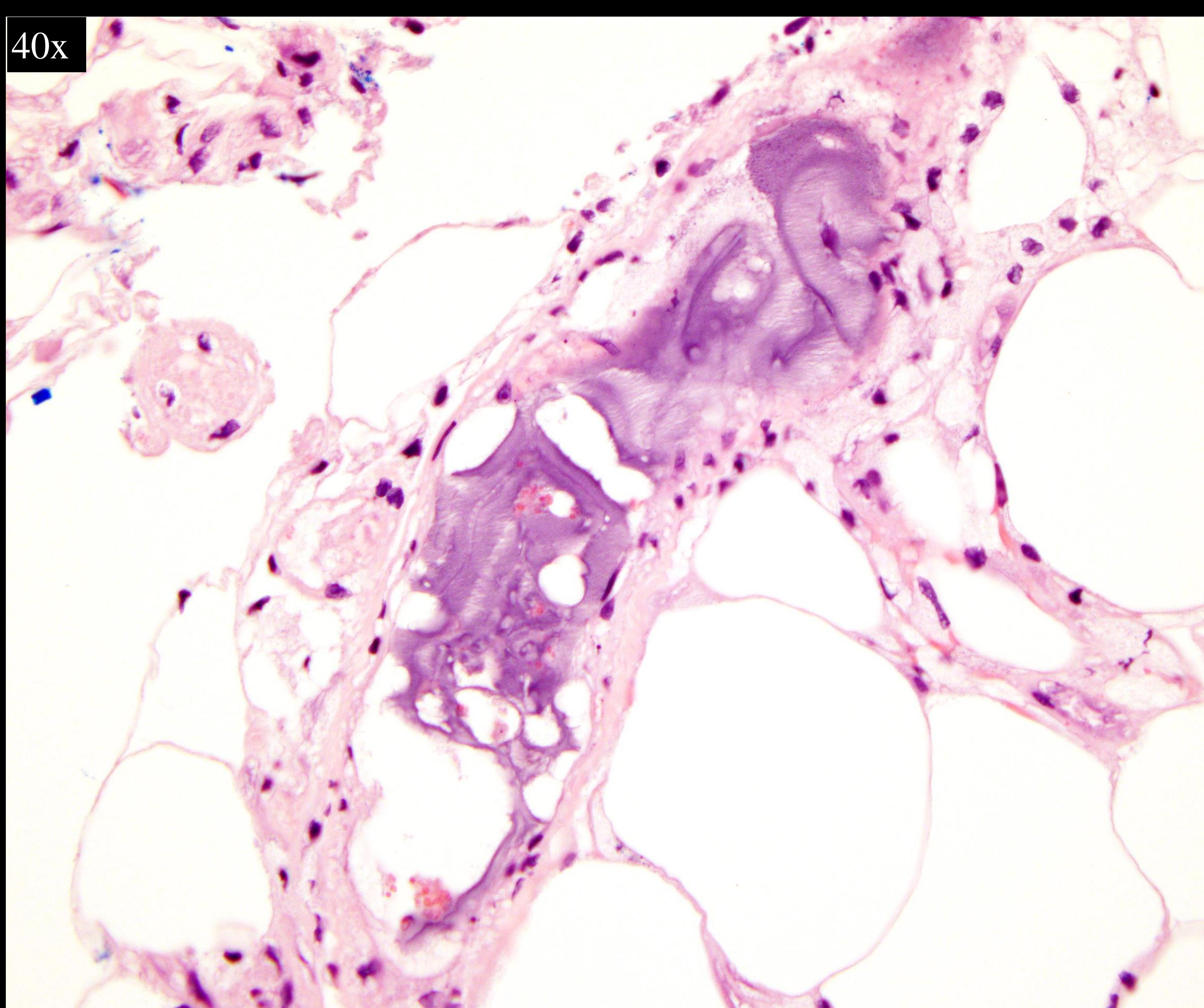

AT THE FOREFRONT

**UChicago
Medicine**

Section of Dermatology

Case #7



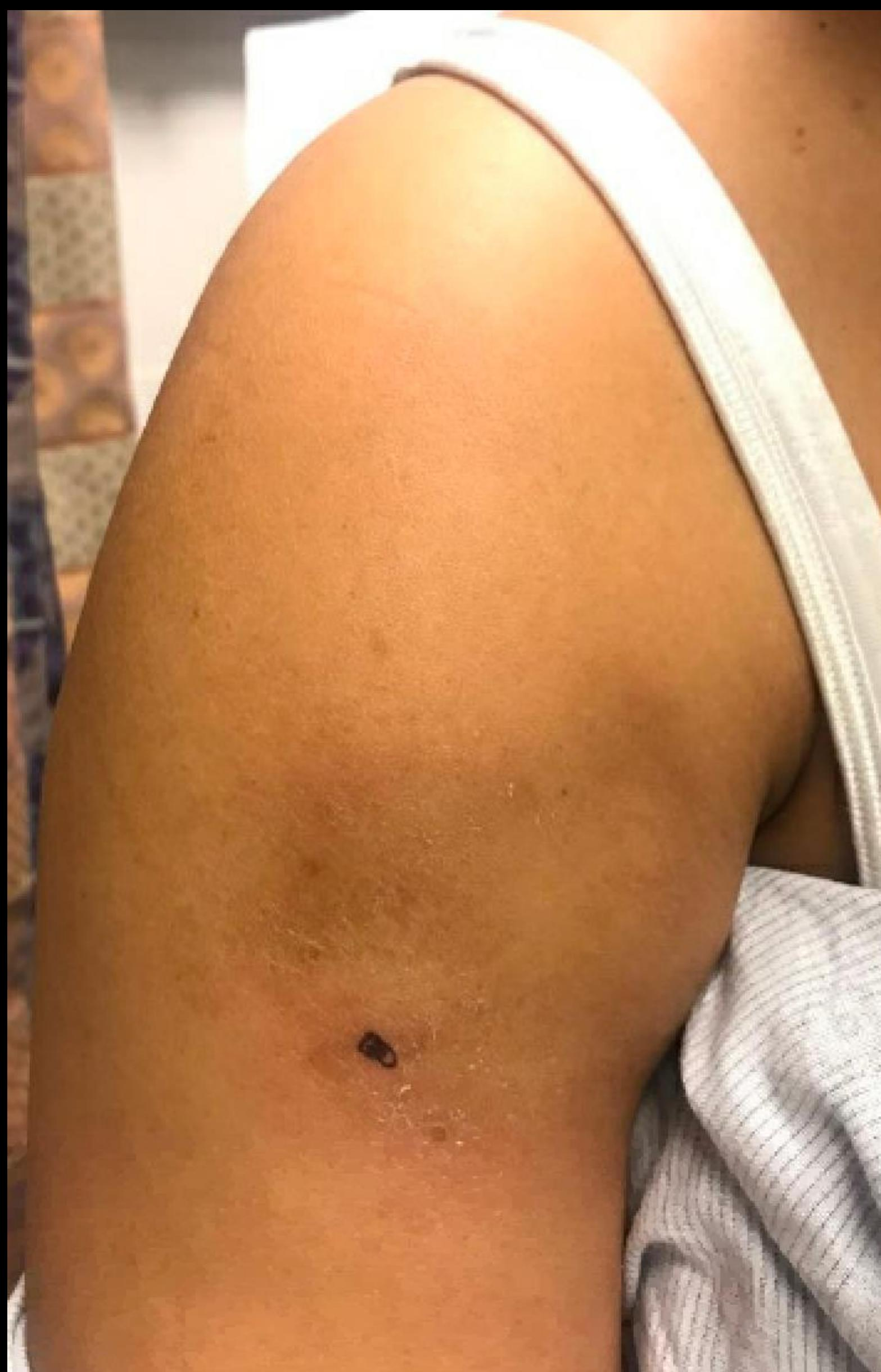

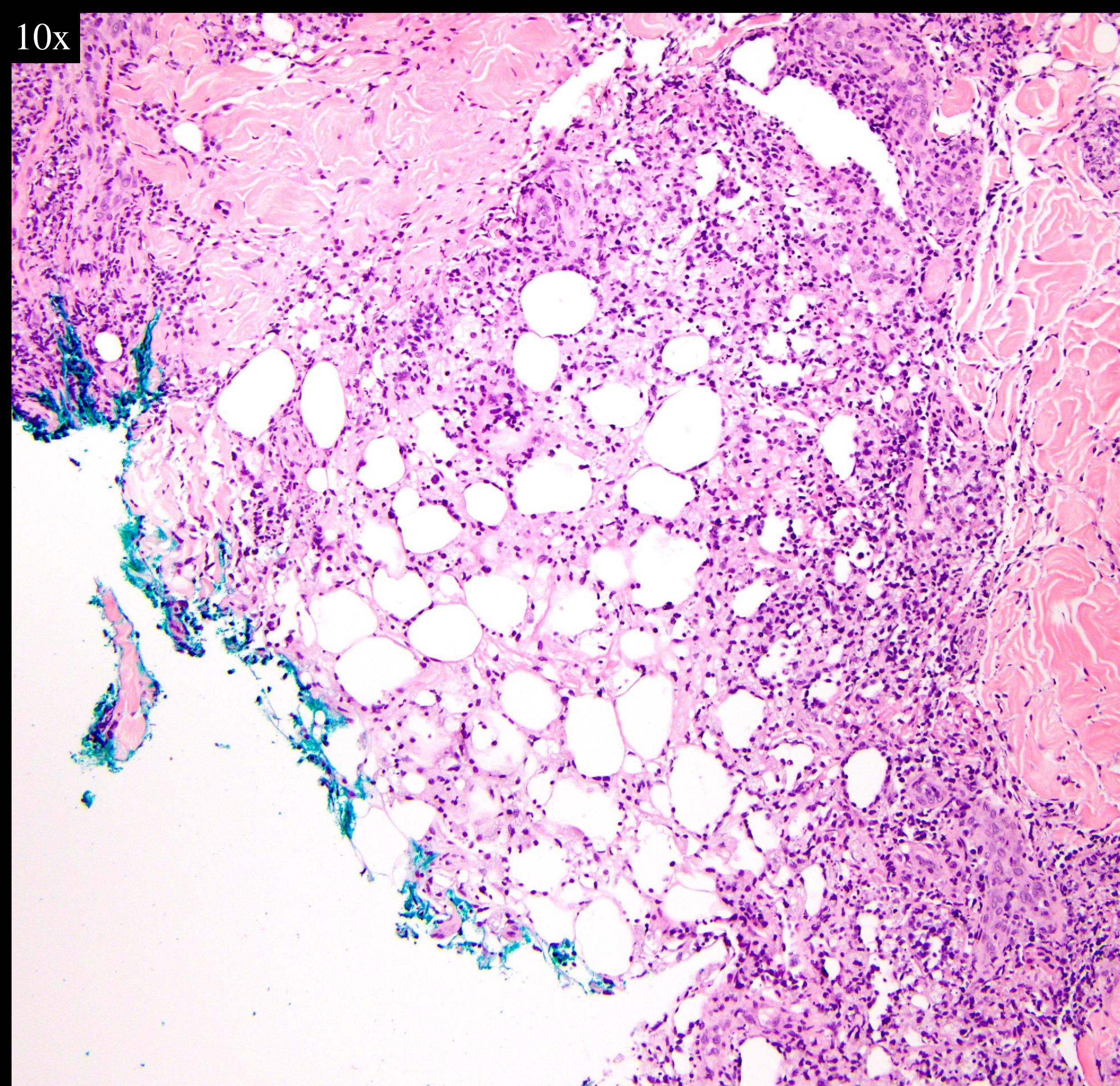

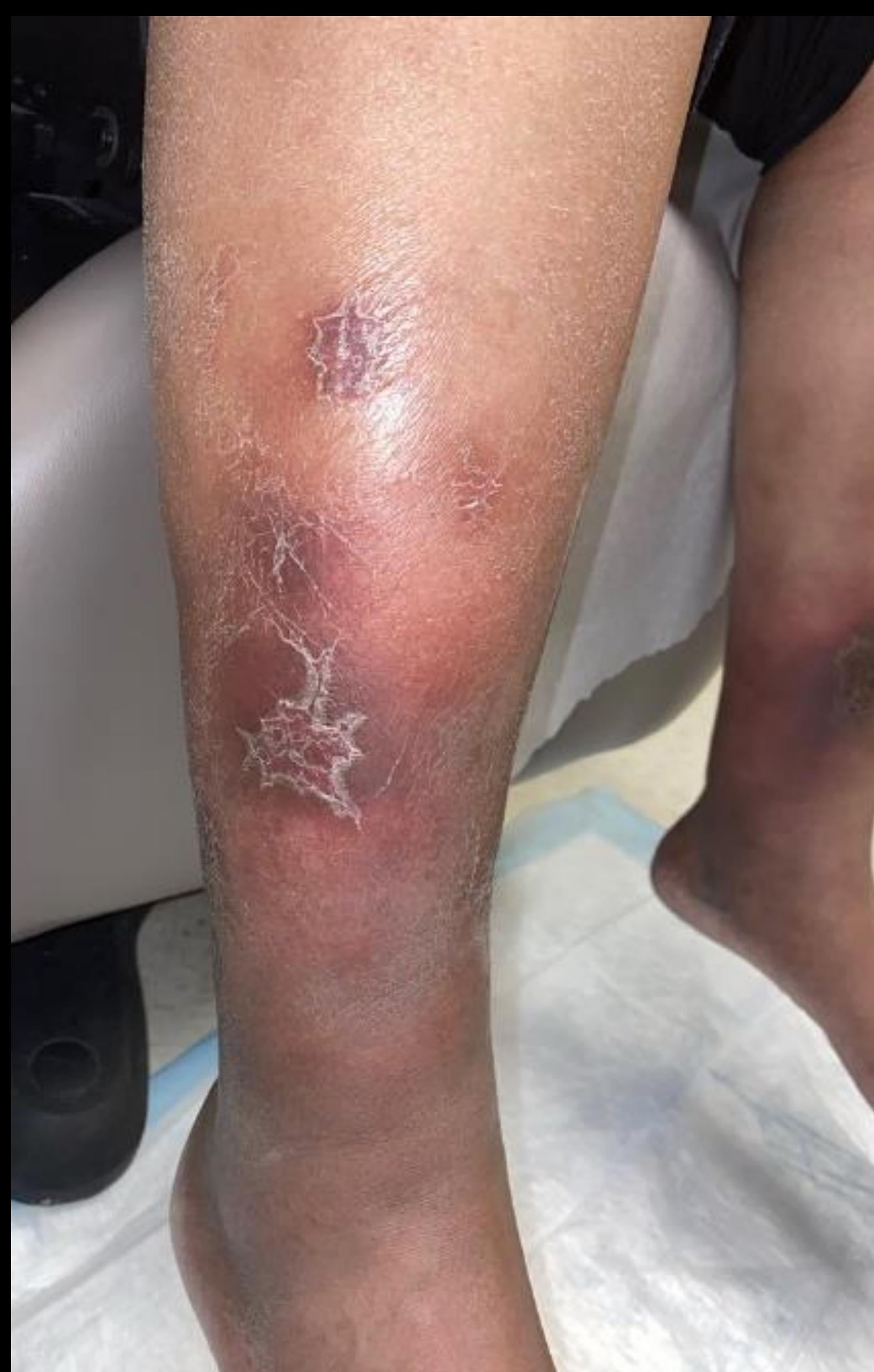

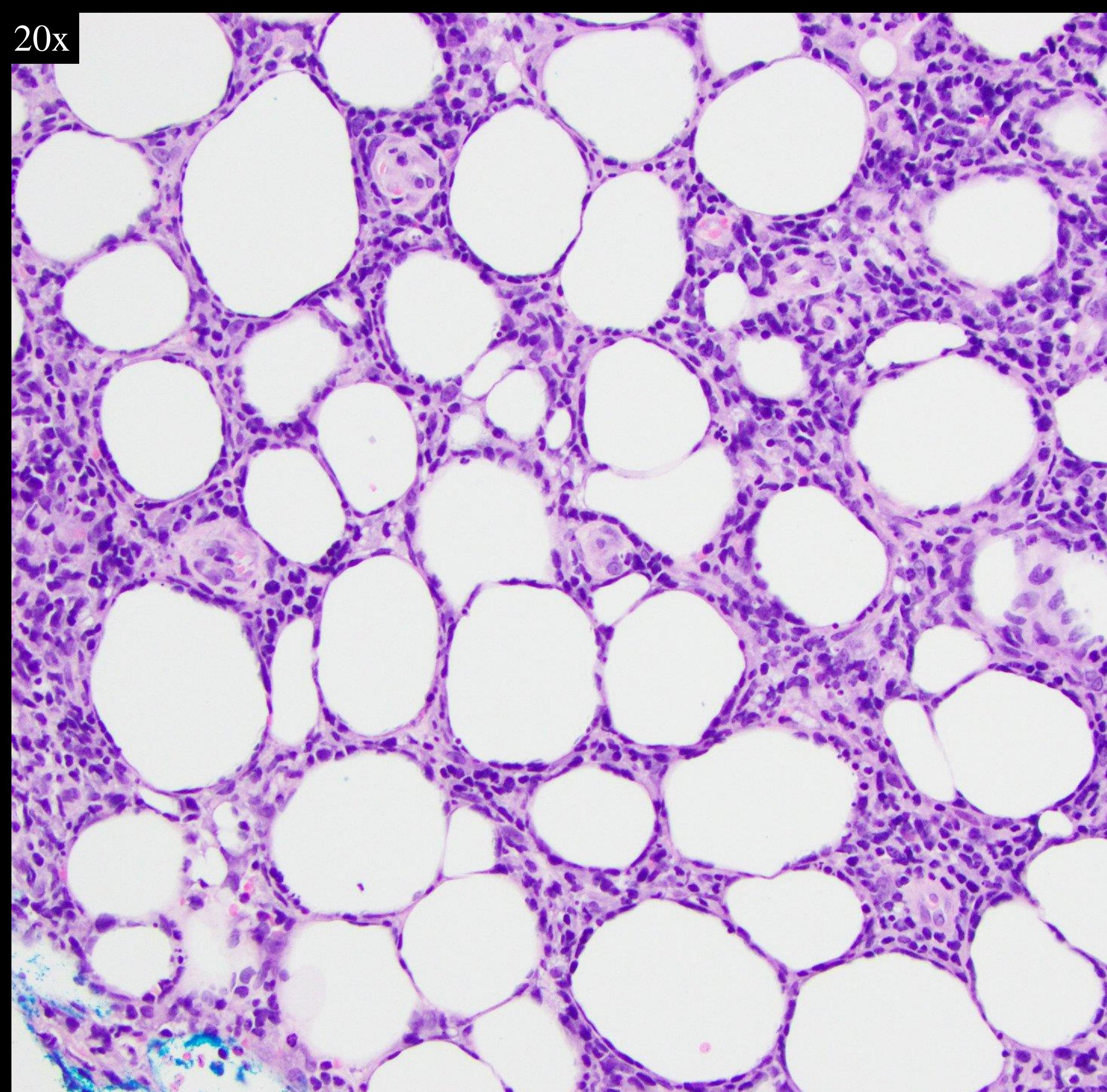

AT THE FOREFRONT

**UChicago
Medicine**

Section of Dermatology

Case #8

Left foot



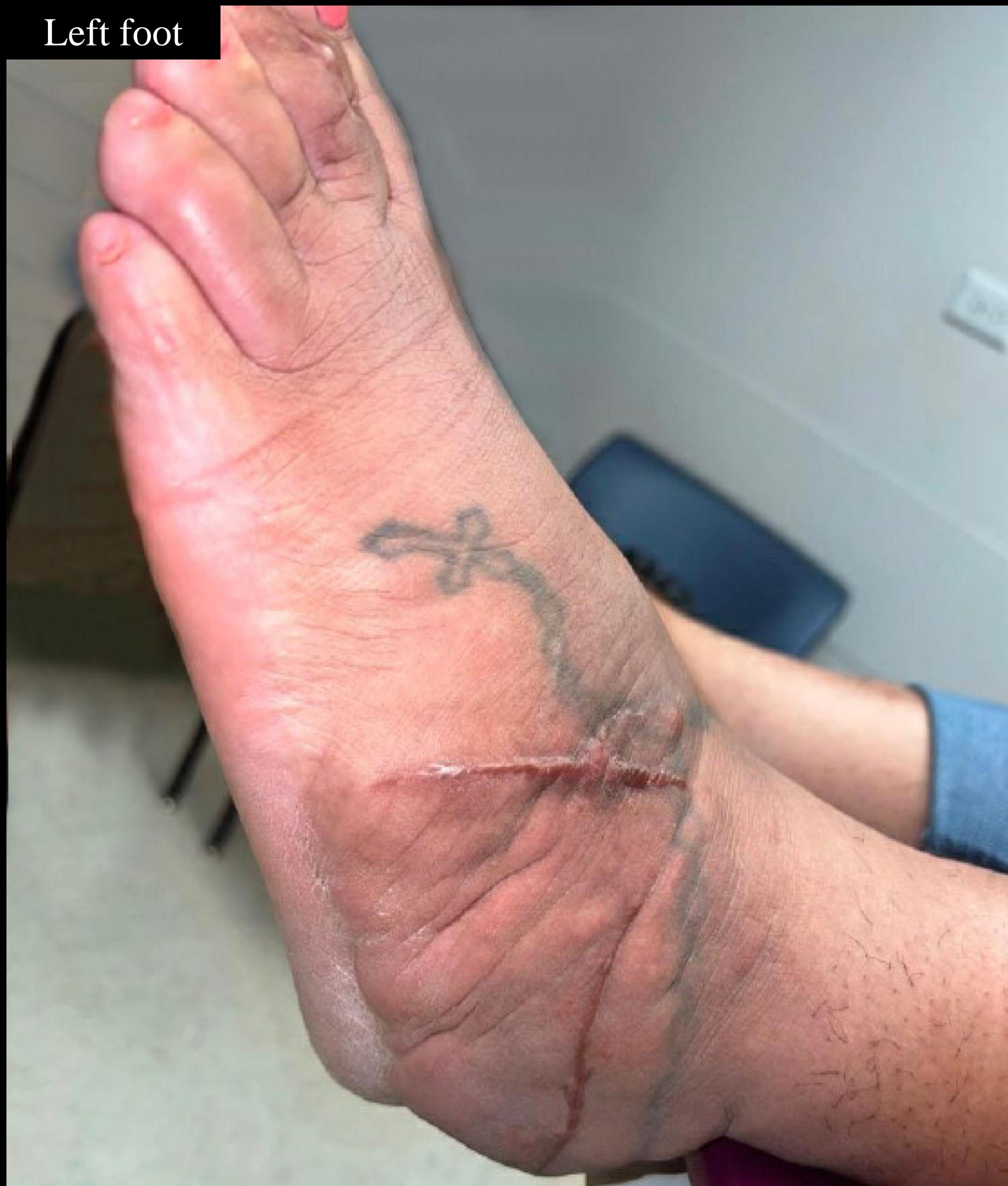

Right foot



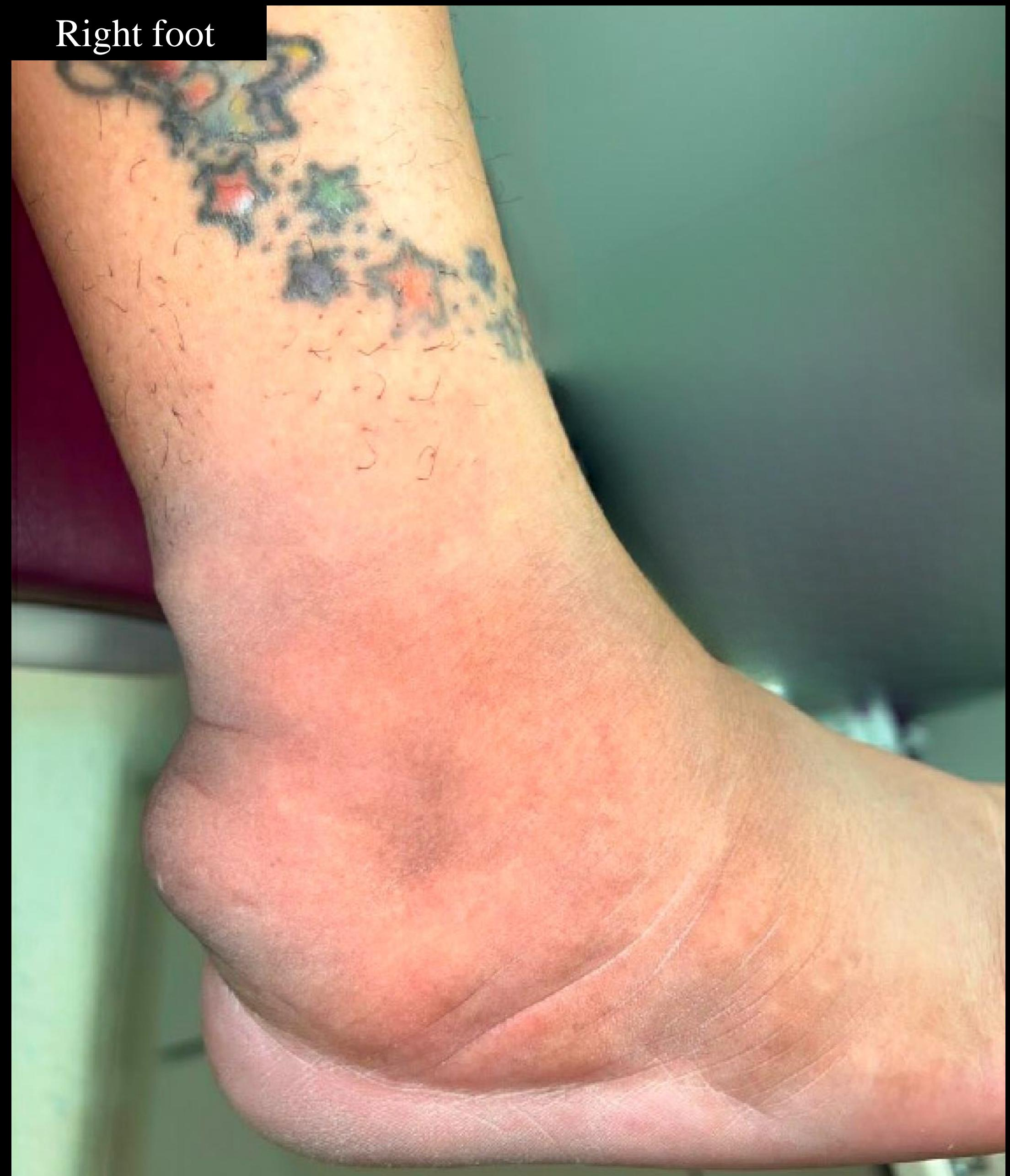

4x



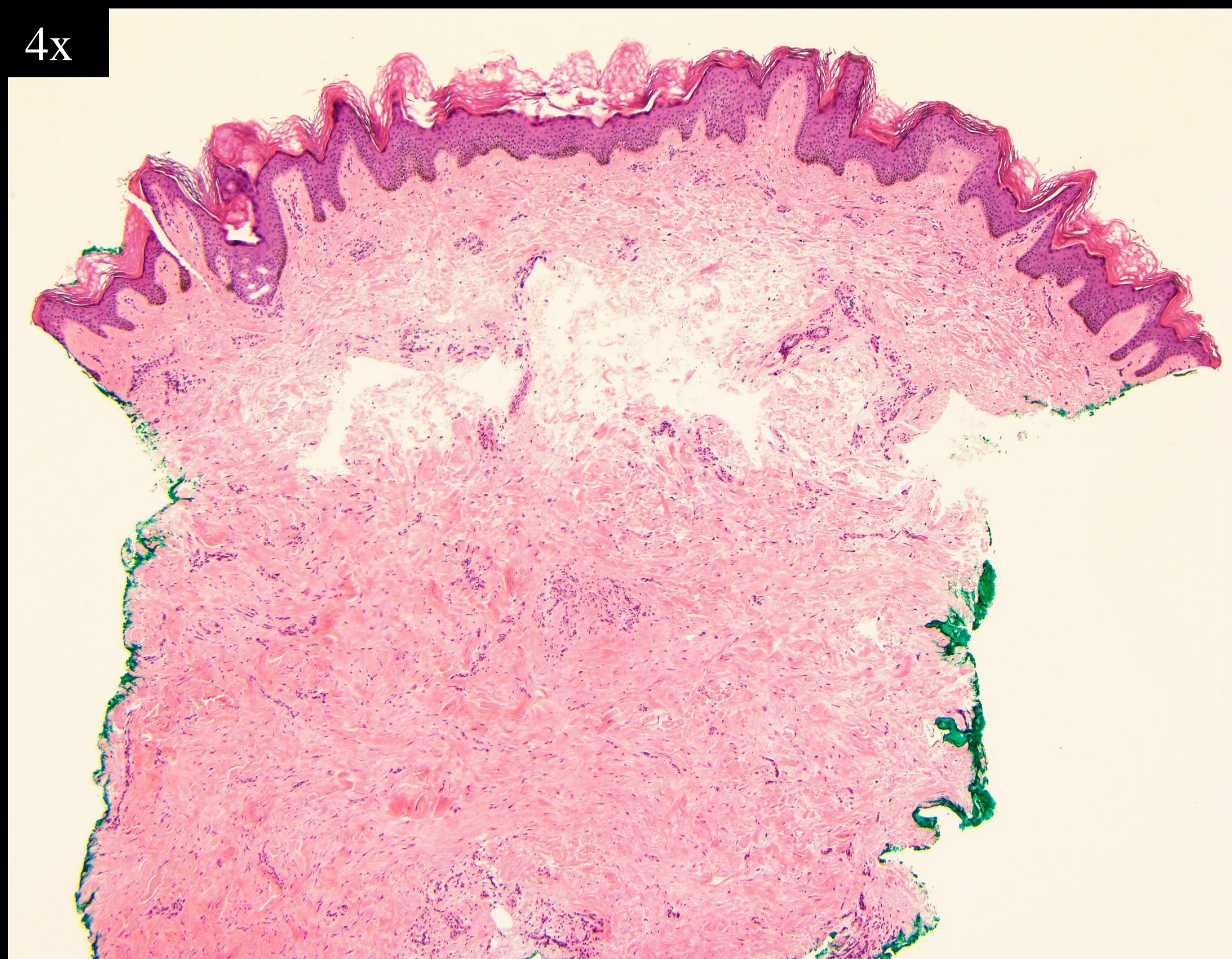

20x

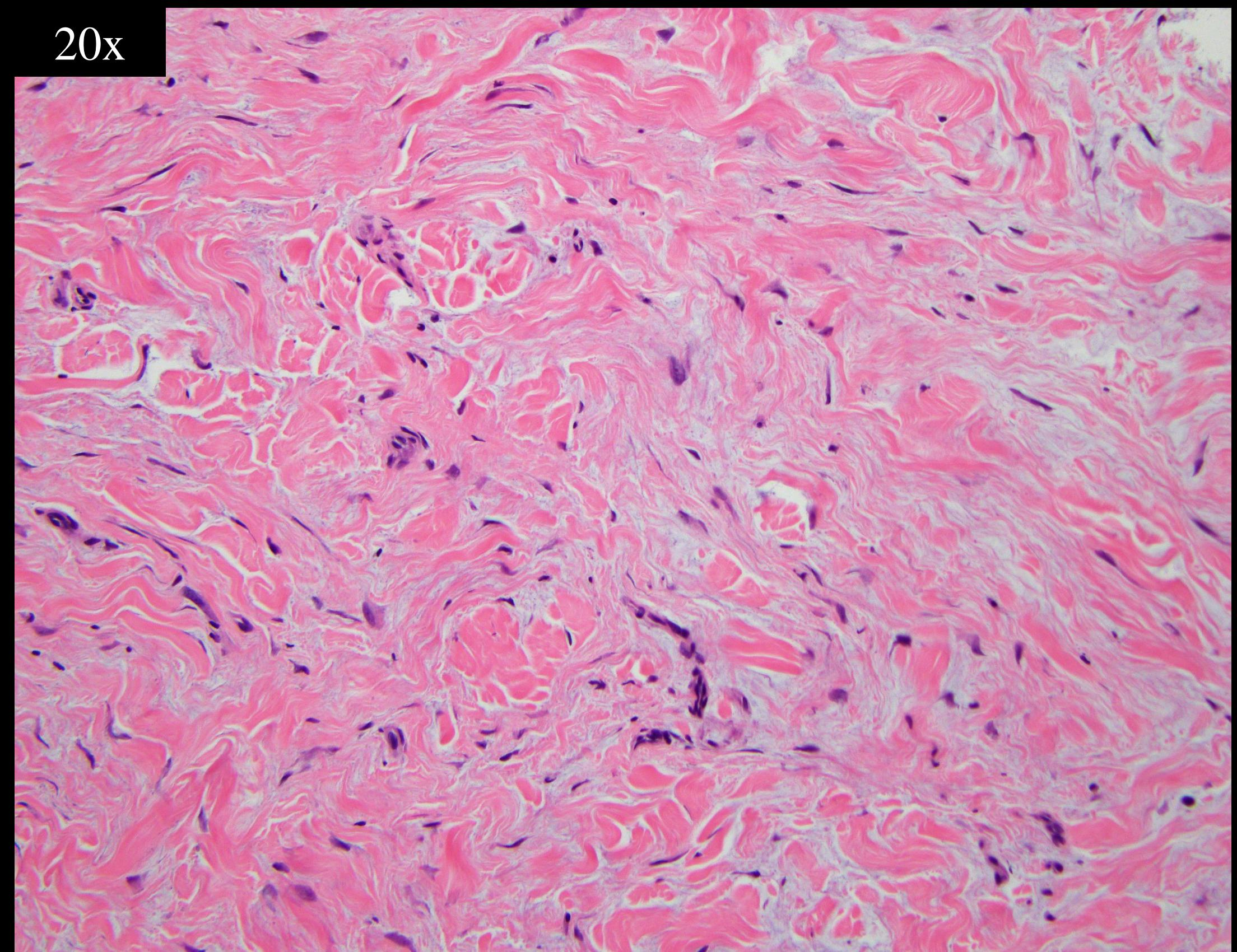

AT THE FOREFRONT

**UChicago
Medicine**

Section of Dermatology

Case #9



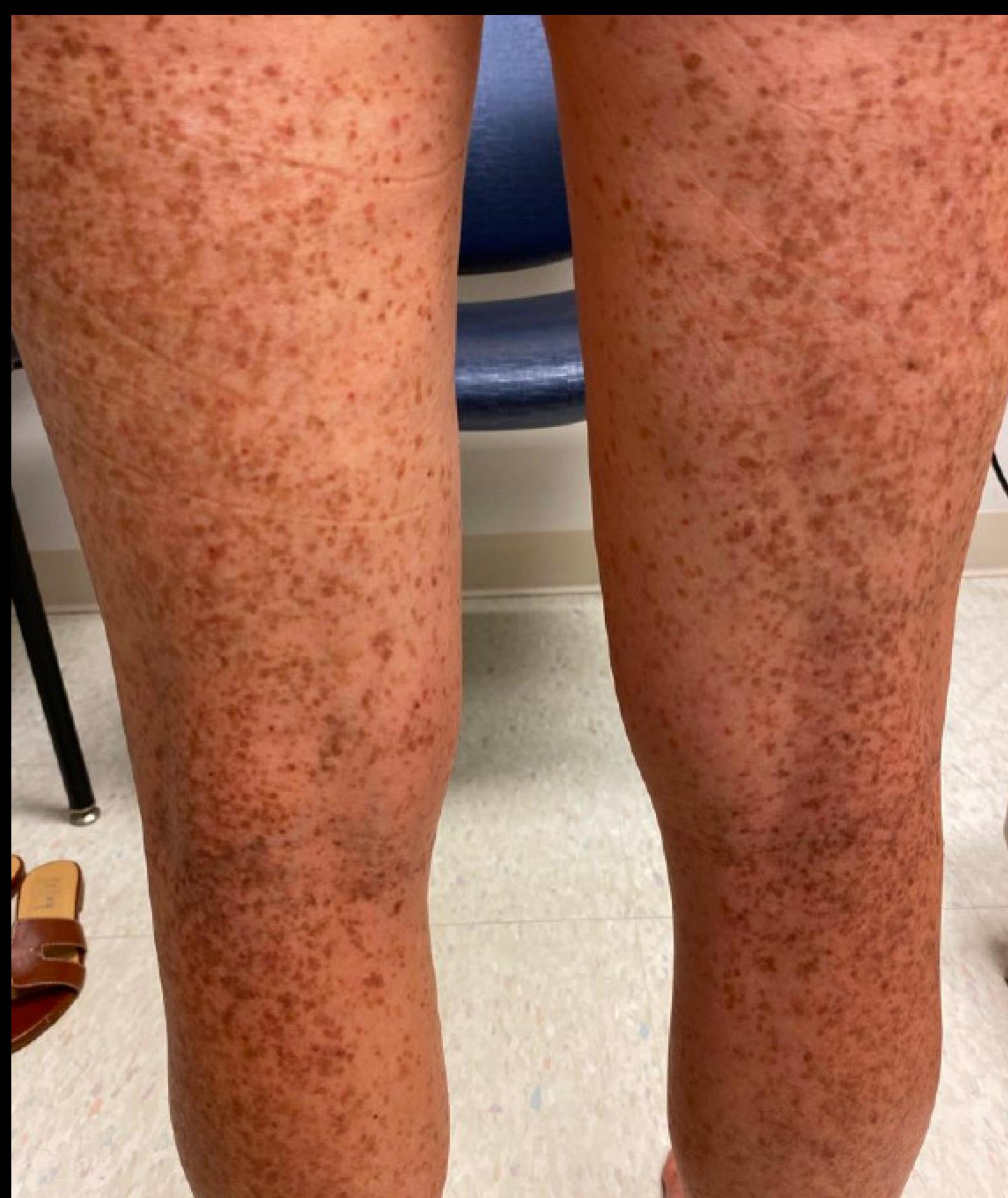

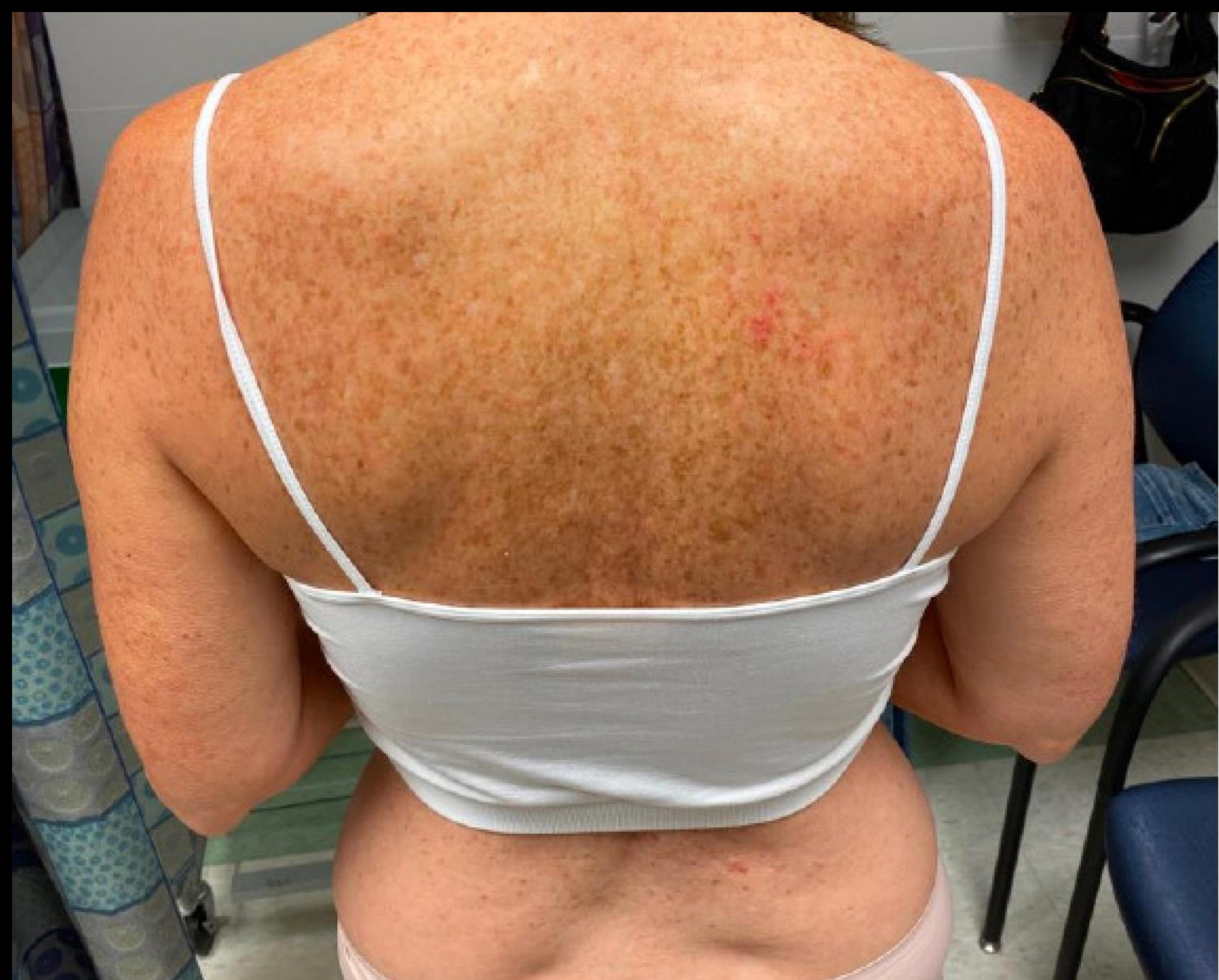

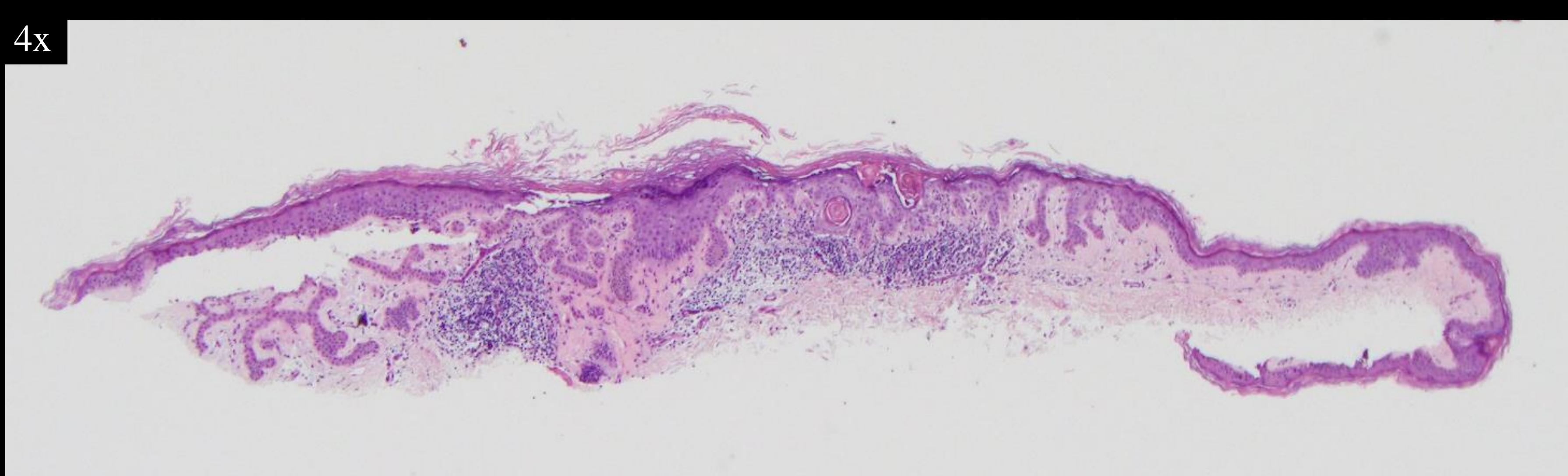

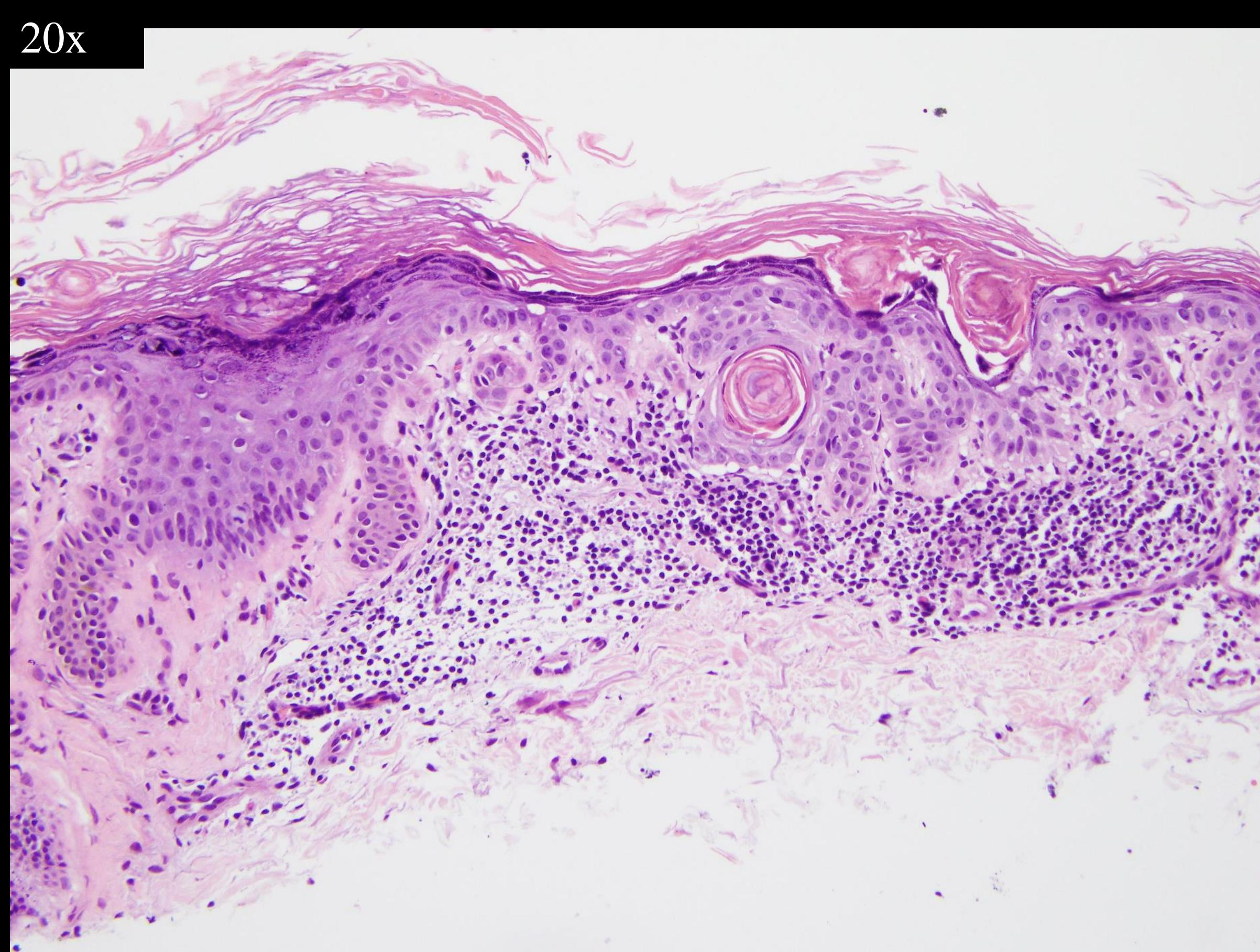

AT THE FOREFRONT
**UChicago
Medicine**

Section of Dermatology

Case #10



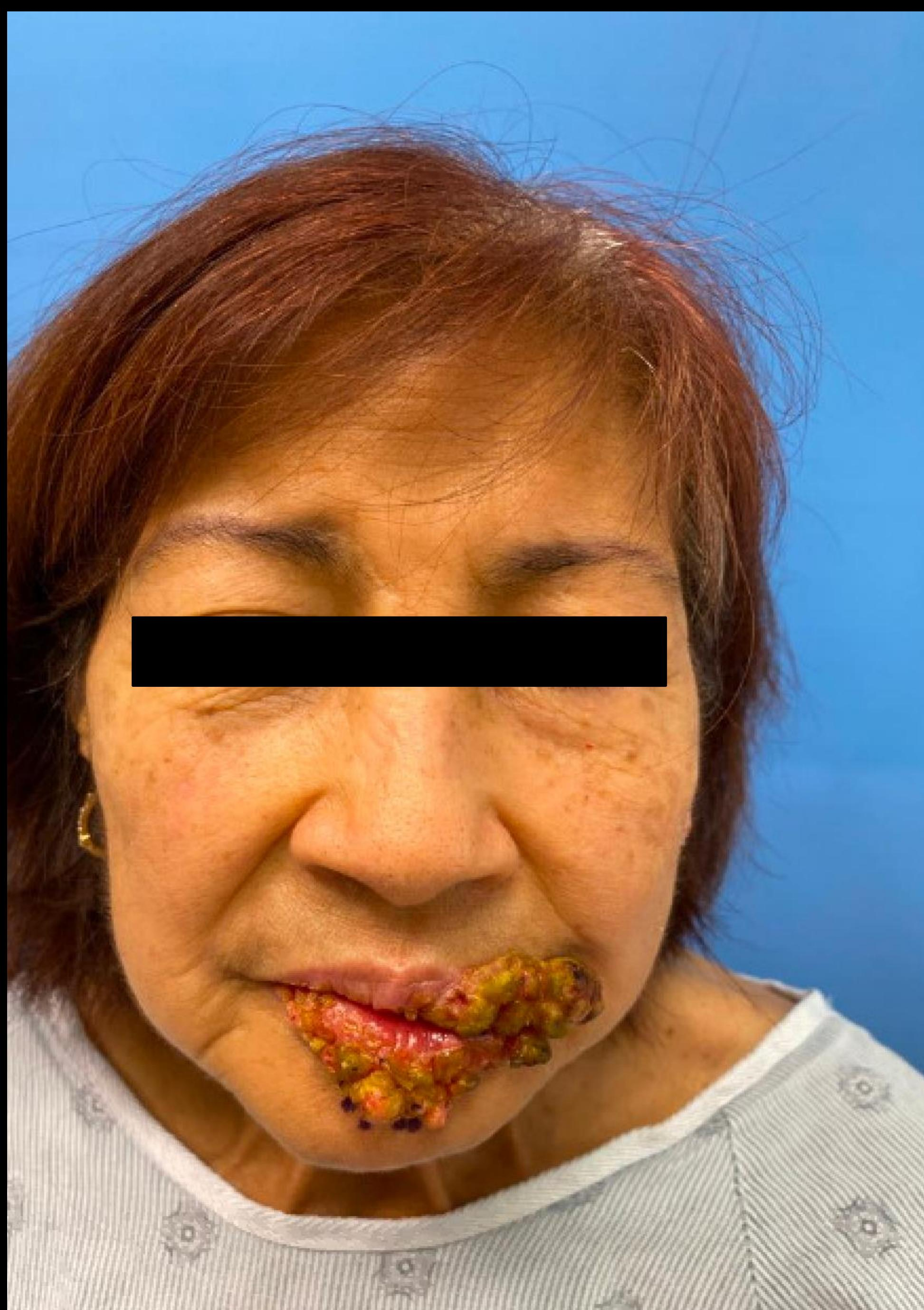

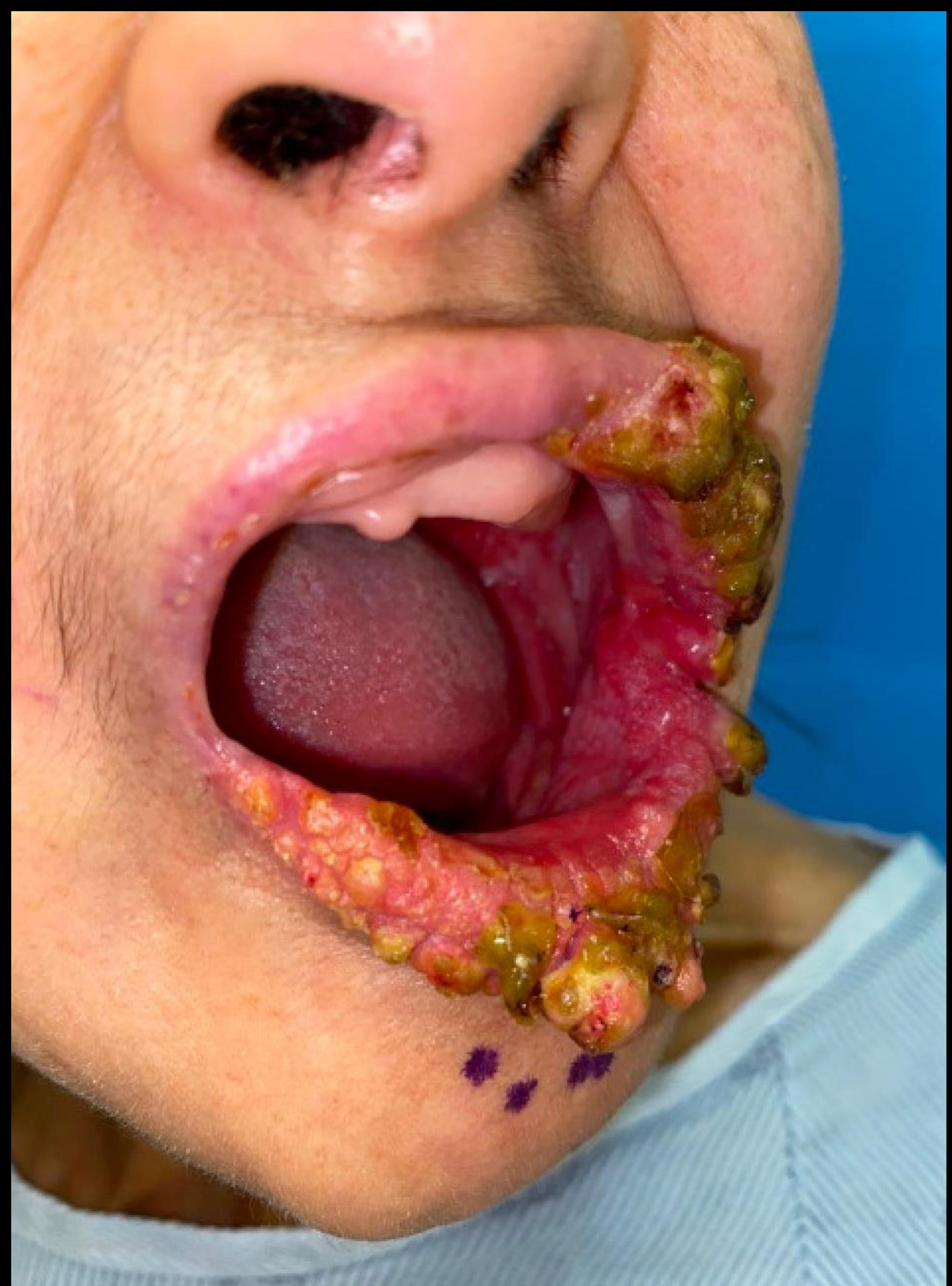

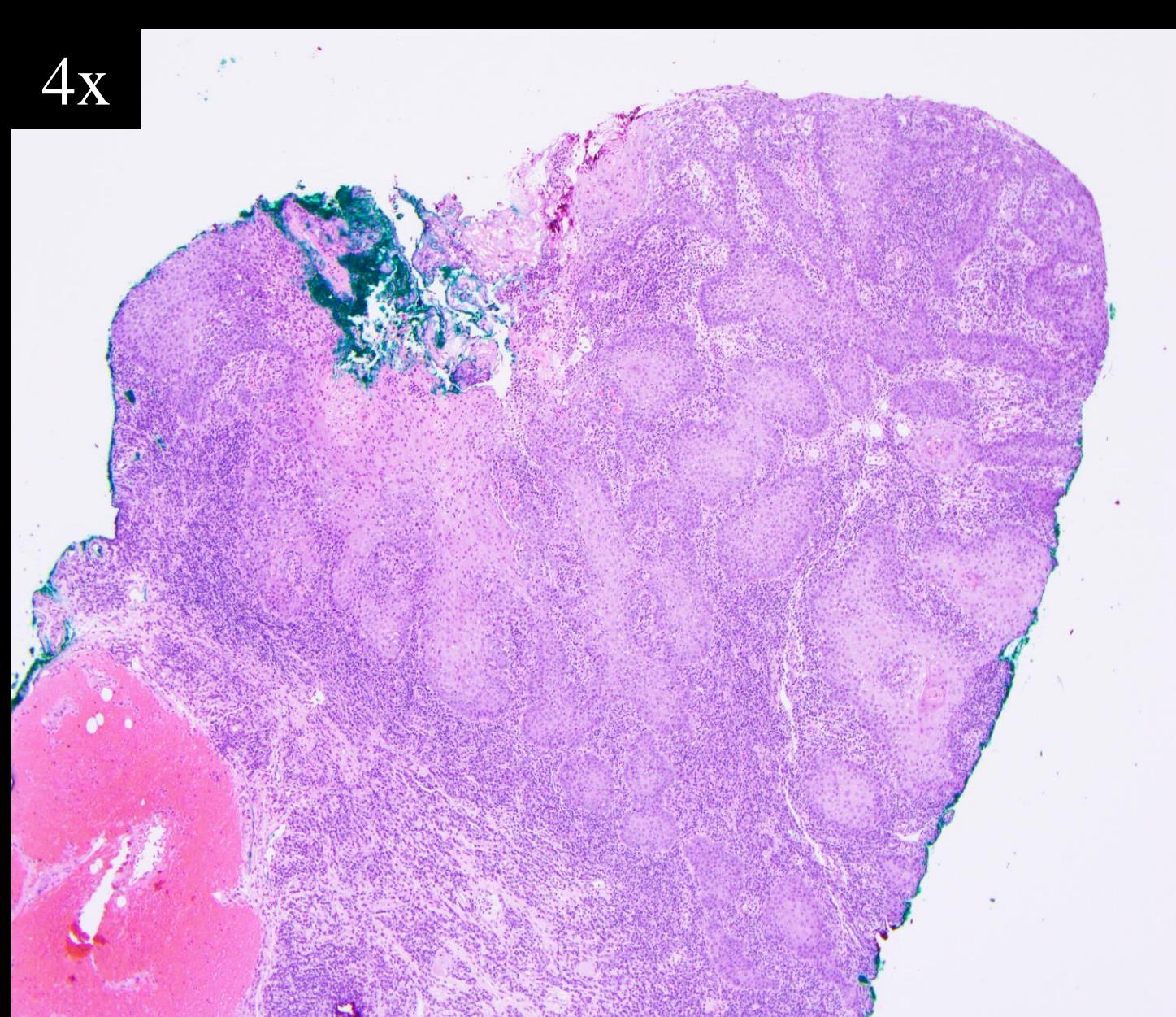

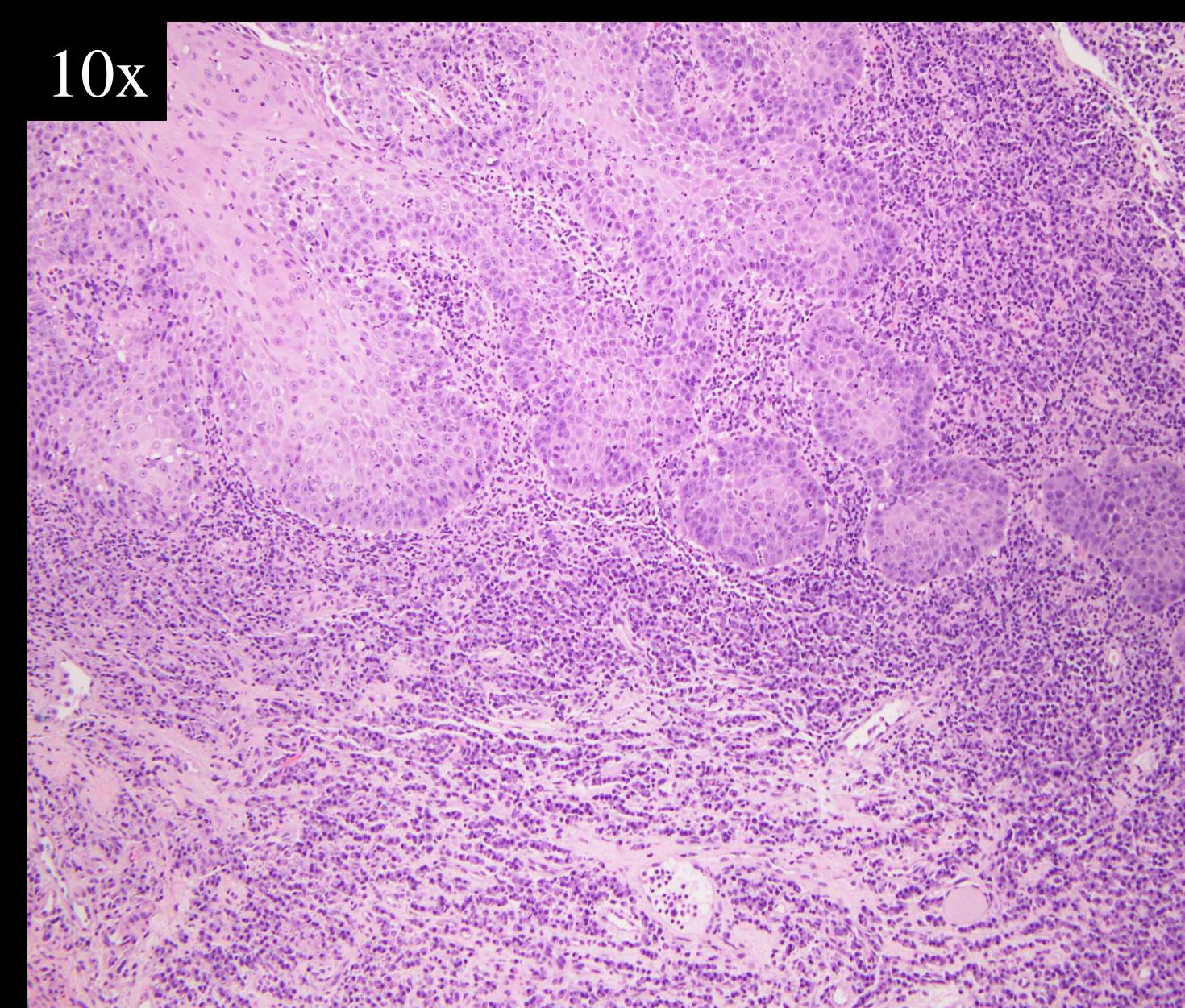

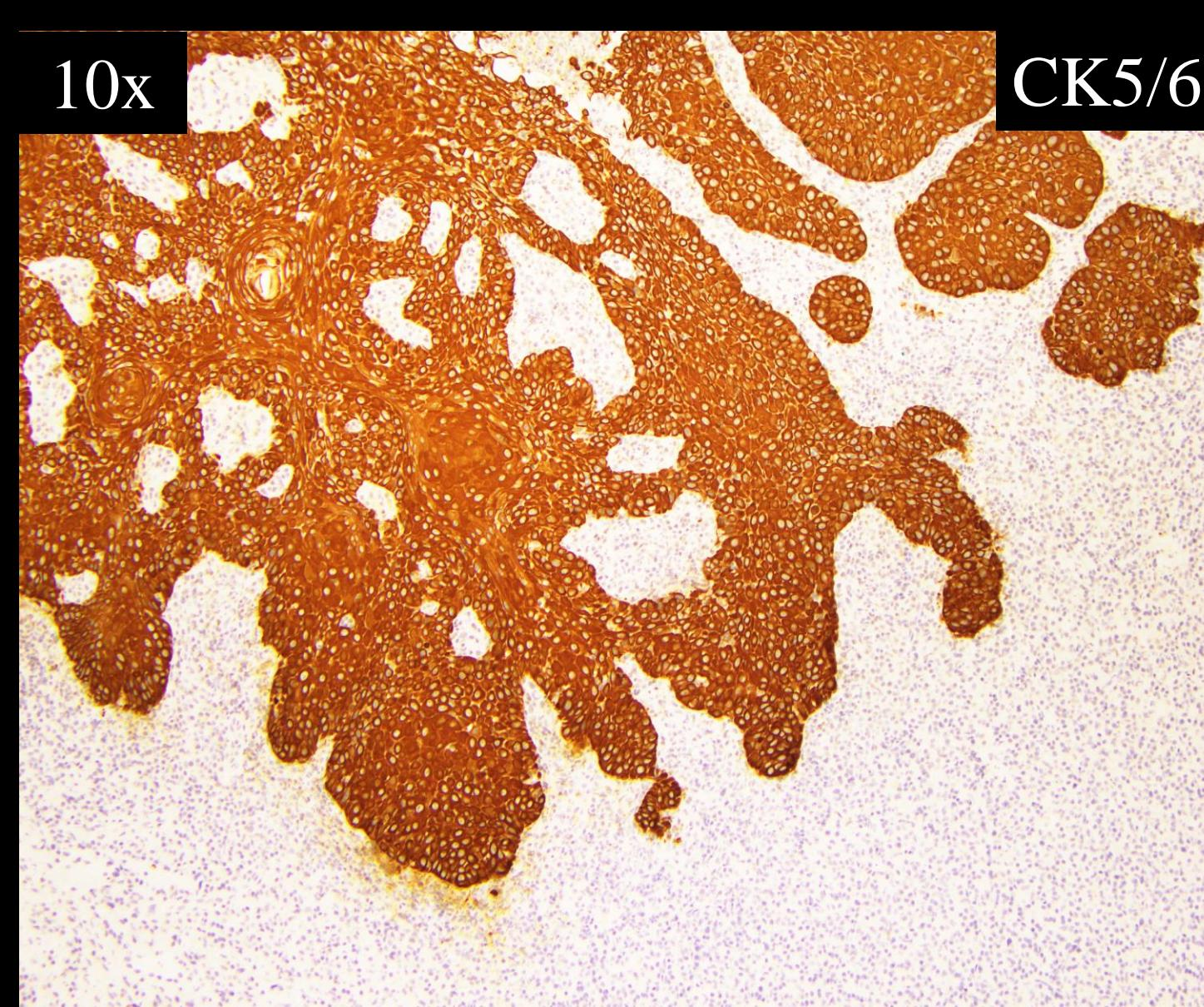

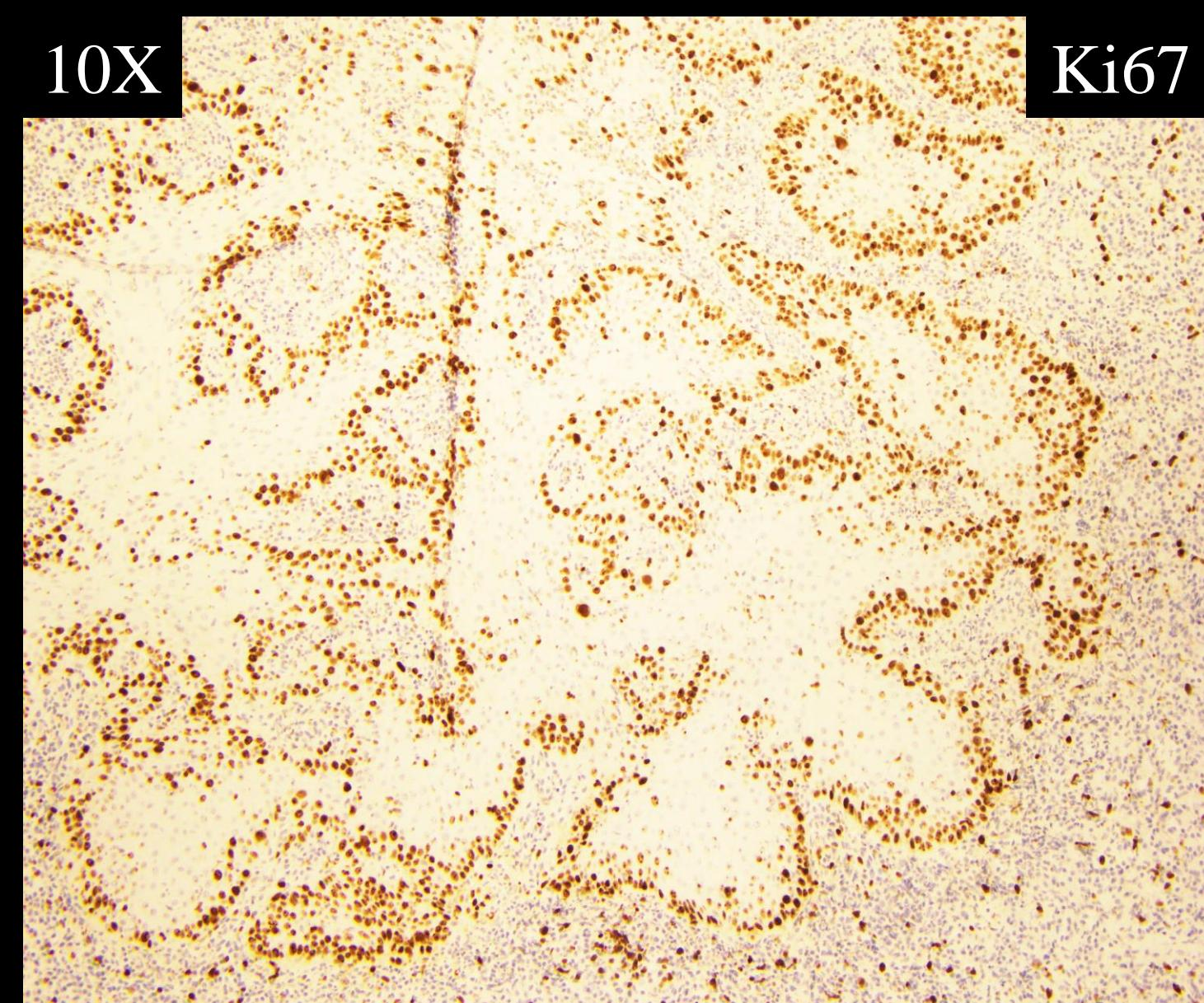

AT THE FOREFRONT
**UChicago
Medicine**

Section of Dermatology